

# MI-COD

MSS INDIA- Case Of the Day



23/10/2024

Case contributor – Dr (Prof). Rajesh Botchu  
and colleagues

Musculoskeletal Society of India (MSS) &  
Indian Journal of Musculoskeletal Radiology  
(IJMSR), the official publication of MSS India

For MICOD case archives visit <https://www.indianmss.org/>

Check out our latest publication at <https://mss-ijmsr.com/>

*Authentic source of MSK Radiology*

For daily MSK radiology updates & great educational contents, follow us on



@indiamsk  
@IJMSR



@MSKSocietyIndia  
@IJMSR\_MSSIndia



Axial T2 (a) and STIR (b) MRI images of right thigh



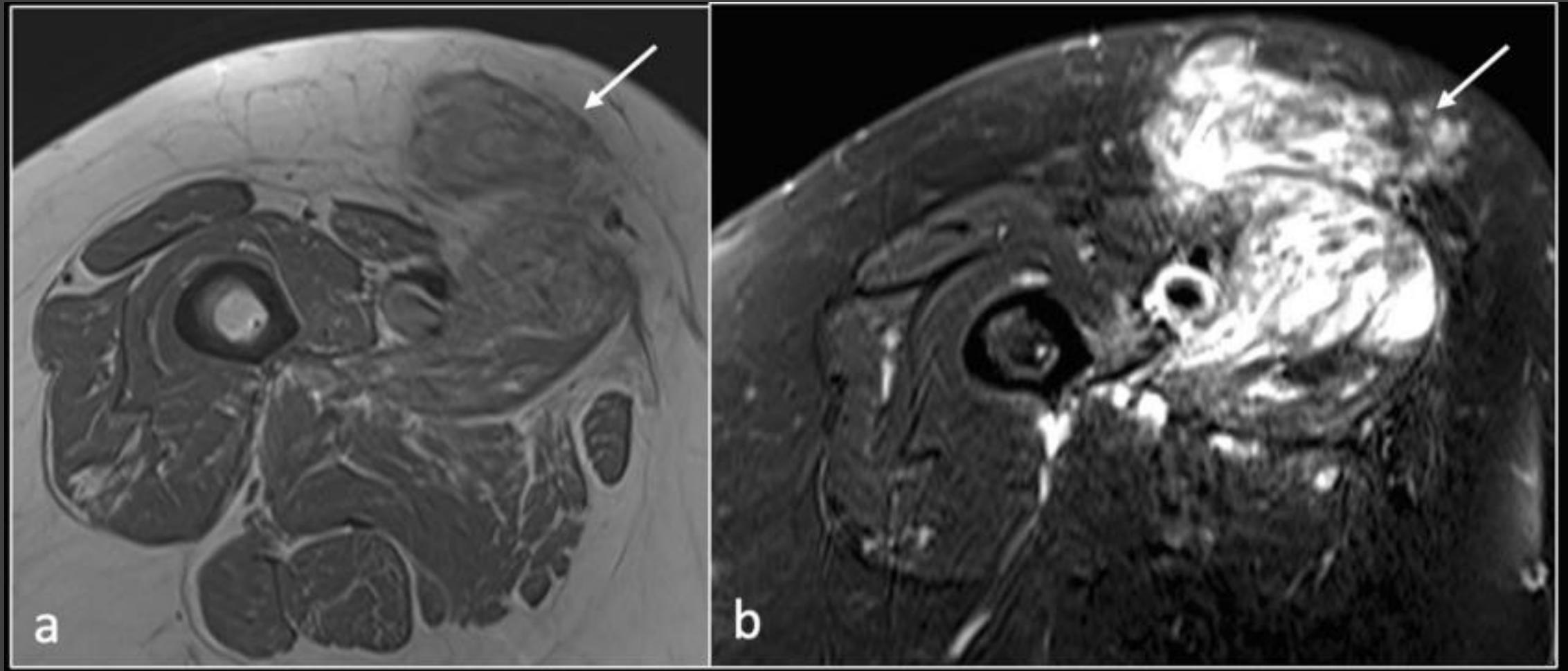

*Findings and possibilities please..*