MICOD - 09/05/24 Case contributor – Dr. Sonal Saran



8 year old boy with swelling in right foot

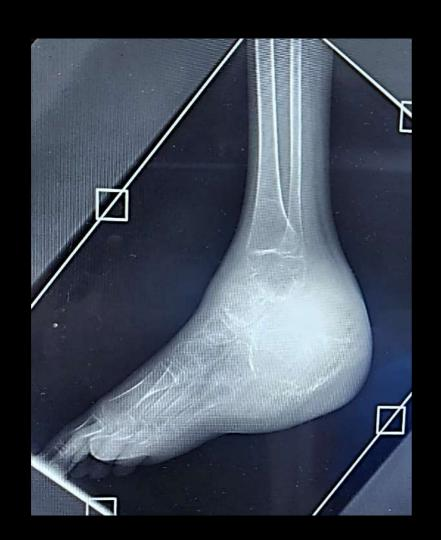

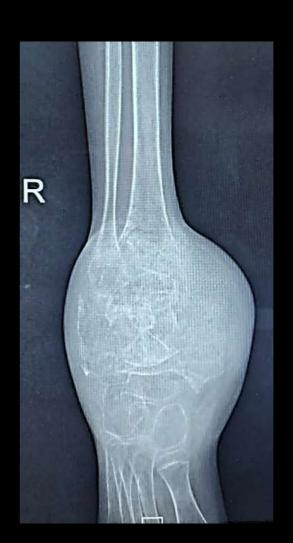

Interestingly there was flexion deformity in right knee too!

Hint: I got this disease from my mom!!!!