## MICOD – 28/08/2024 Case contributor – Dr. Raj Chari

## MI-COD

MSS INDIA- Case Of the Day



## 25-year-old gentleman with alleged history of trauma to the ankle

14:15 hours

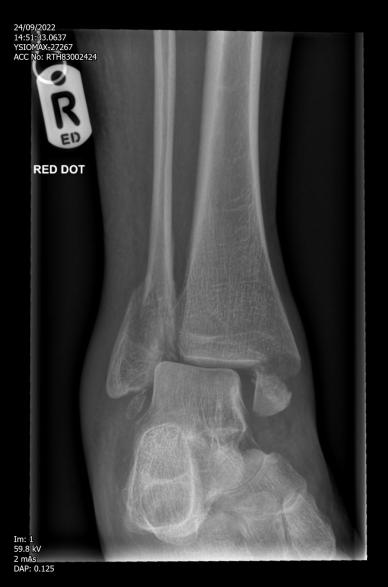

19:05 hours

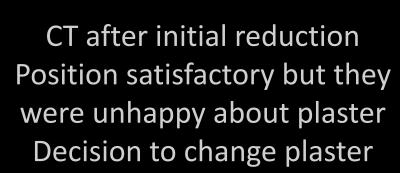

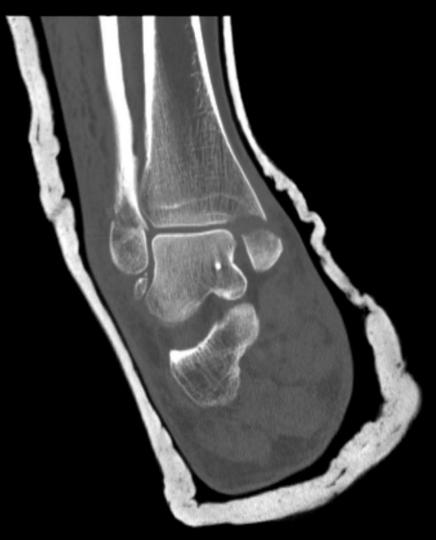

## 25-year-old gentleman with alleged history of trauma to the ankle

19:49 hours

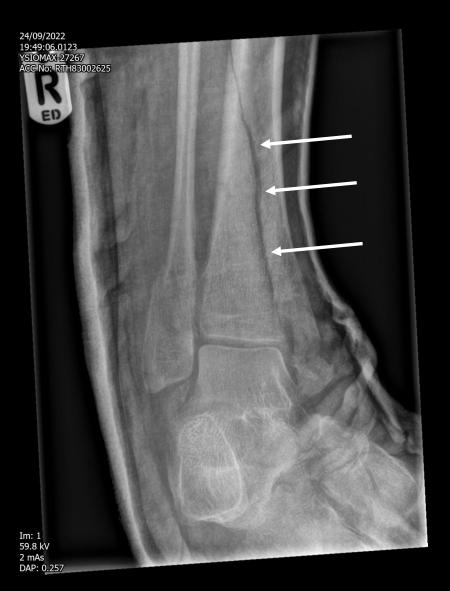

- How can you explain the cause of that fracture seen in the second radiograph?
- What is the incidence of fractures secondary to reduction?
- What investigation should we perform next?

