MICOD – 25/08/2024 Case contributor – Dr. Vikas

MI-COD

MSS INDIA- Case Of the Day



23-year-old gentleman with low backache, stiffness, and intermittent fever for past 1 year

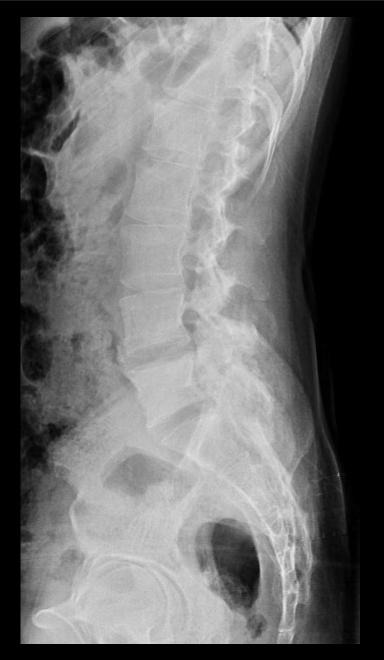

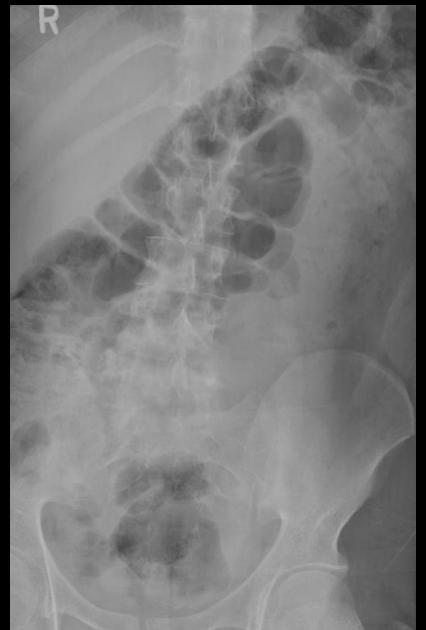

23-year-old gentleman with low backache, stiffness, and intermittent fever for past 1 year

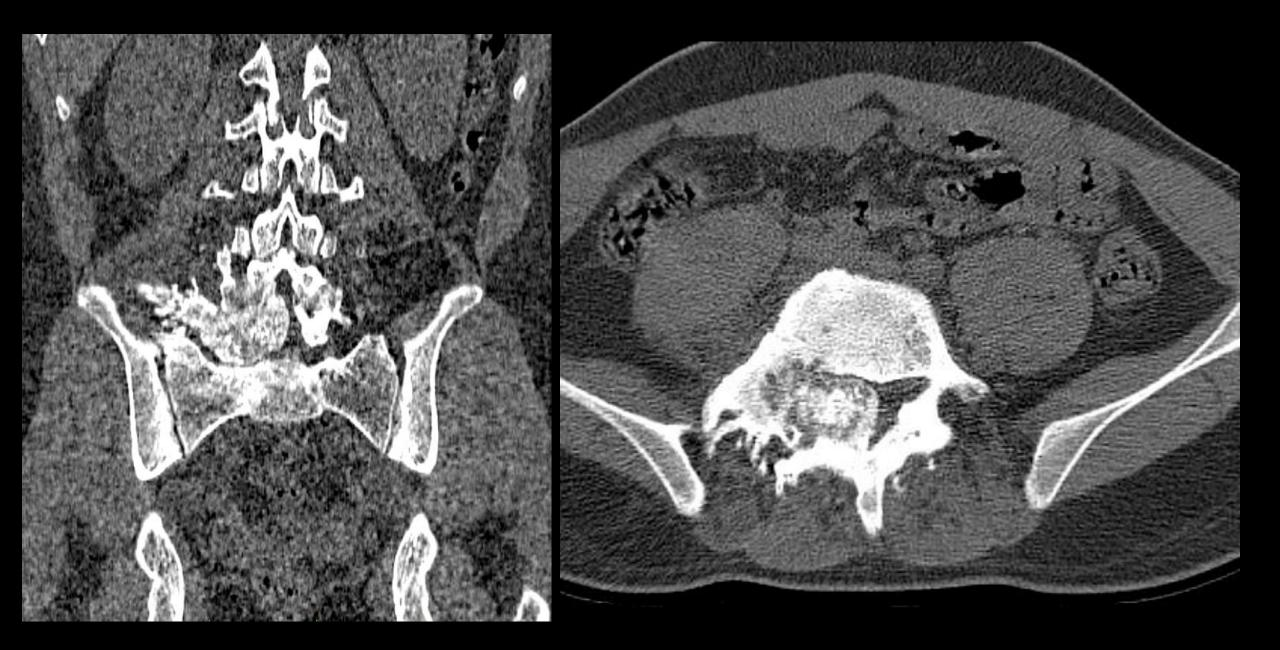

23-year-old gentleman with low backache, stiffness, and intermittent fever for past 1 year







