MICOD – 25/07/2024 Case contributor – Dr. Chinmay P. Mehta

MI-COD

MSS INDIA- Case Of the Day



THE ENTRAPPED SERIES

#Happy Wedding Season



23-year-old cricketer with non united fracture. Trauma 14 months old. He used to be a finger spinner but has now switched to a wrist leg spin. What could be the possible etiologies?



Image 15: 64(86) www.alamy.com

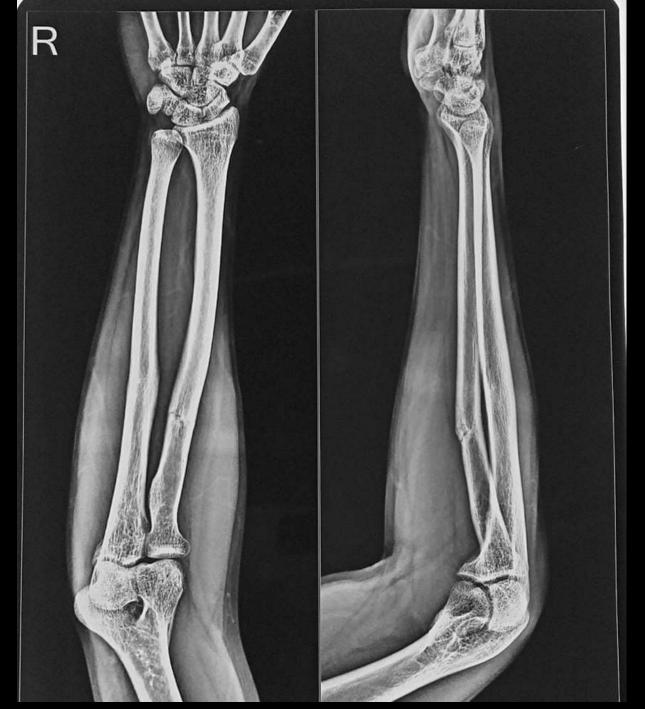



US of the fracture site

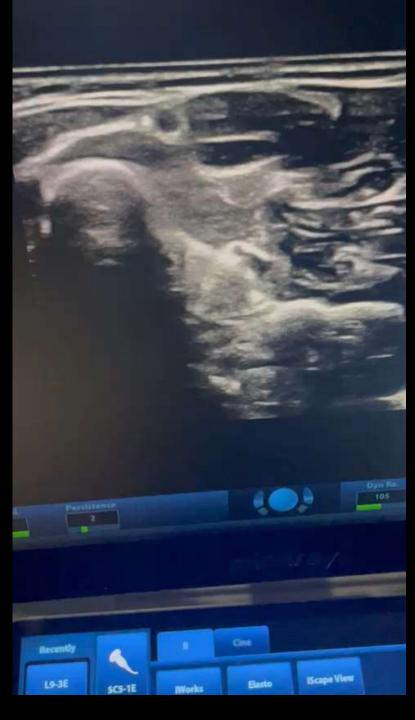

MRI





