

MICOD – 27/06/2024

Case contributor – Dr. Praveen Kumar Chinniah

# MI-COD

MSS INDIA- Case Of the Day



# Scannogram of 83-year-old lady



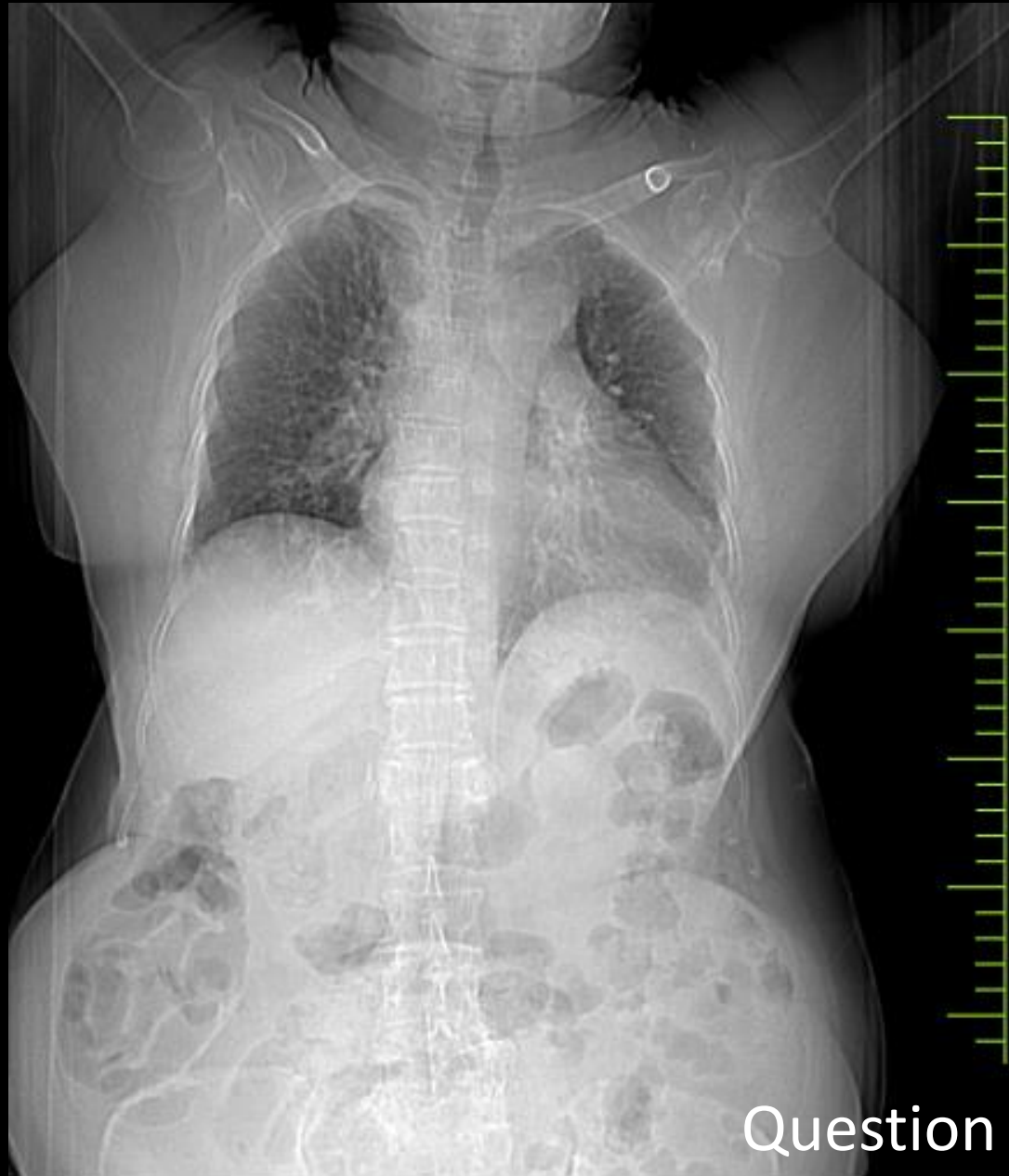

Clue



*Described this entity  
One of his famous quotes is  
"Work itself is a pleasure"*