

MICOD – 30/05/2024

Case contributor – Dr. Rajesh Botchu

MI-COD

MSS INDIA- Case Of the Day





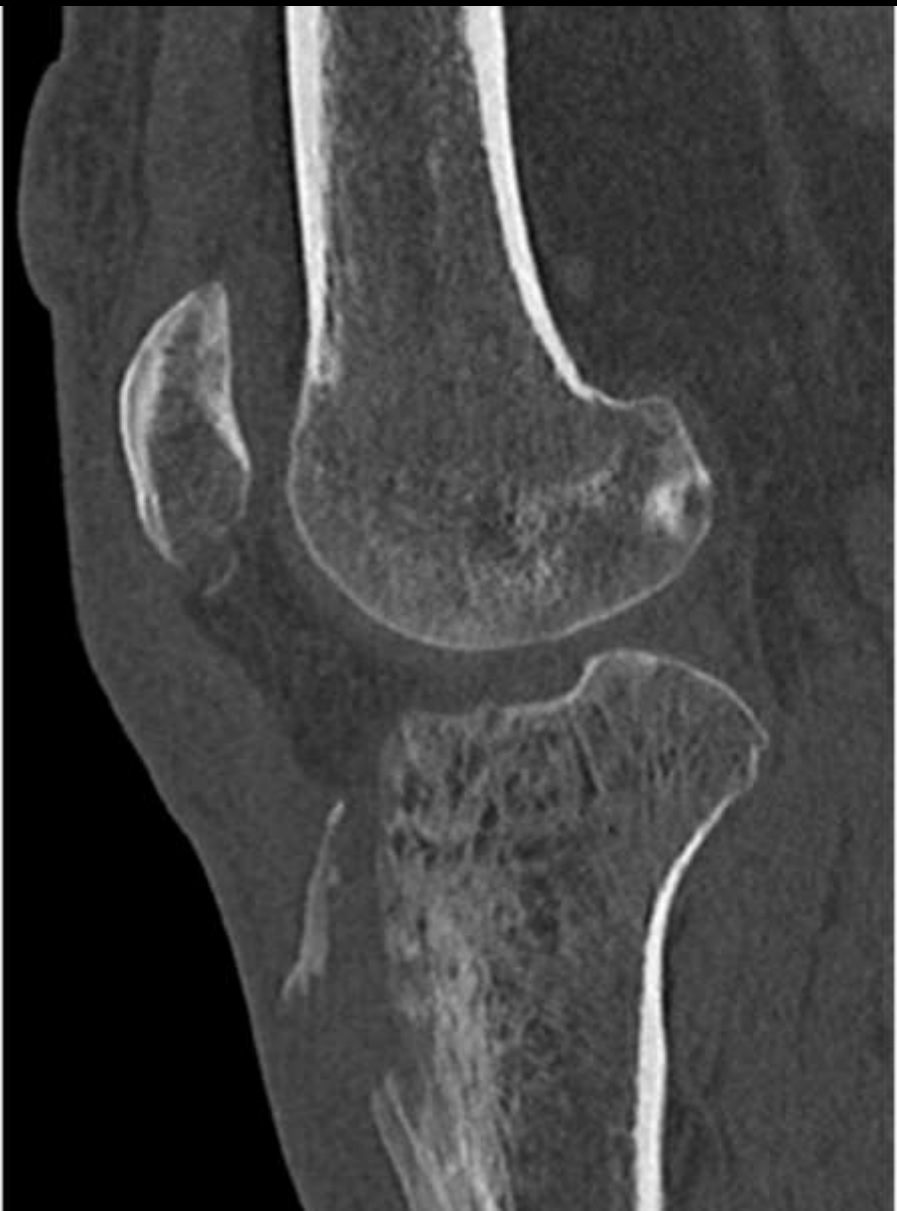

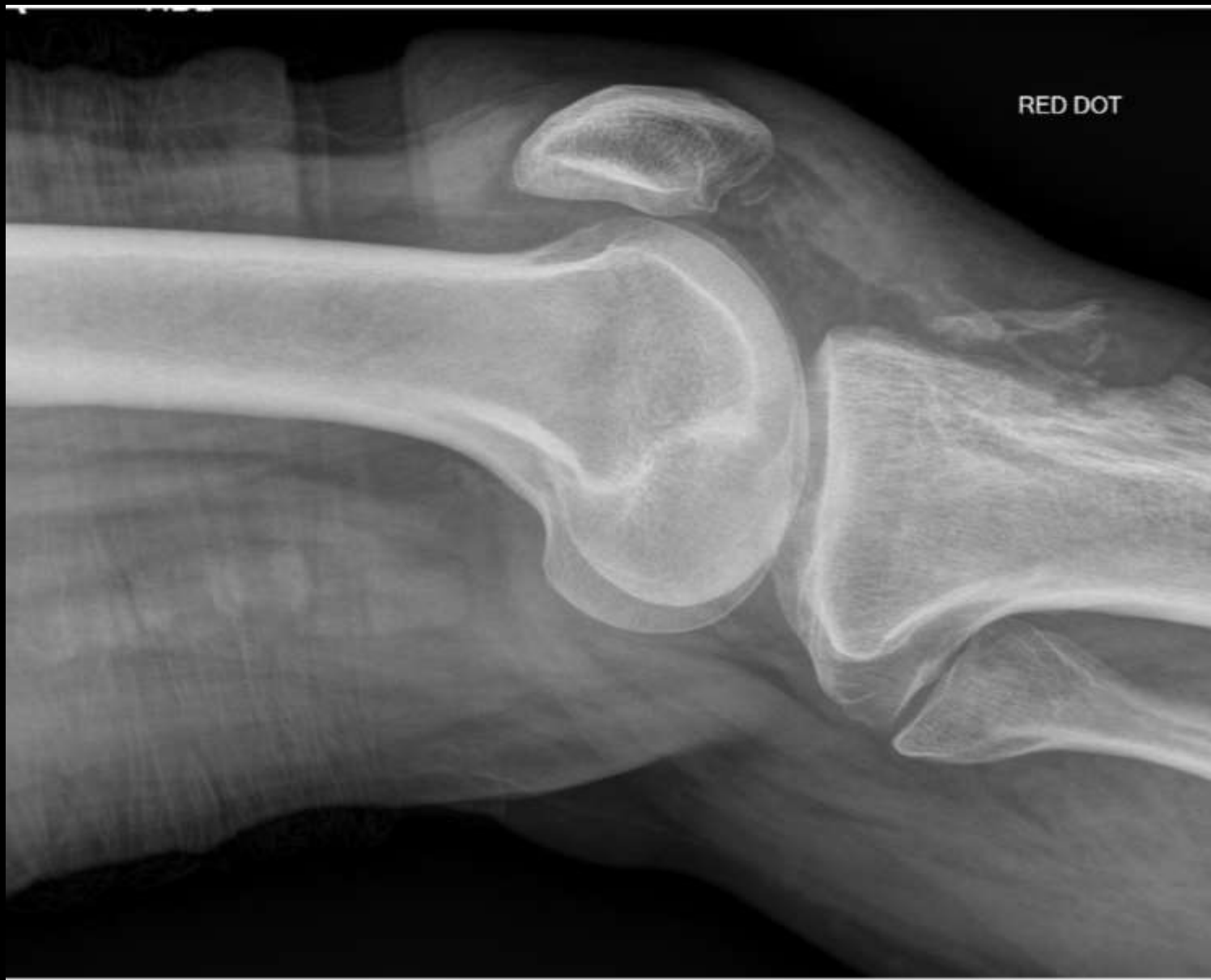

SWELLING AT TIBIAL TUBEROSITY

