#### MICOD -06/04/2024

Case contributor – Dr. Pushpa B. T, Dr. Aishwarya P (Ganga Hospital, Coimbatore)



## · CASE 3

### 37 y Gentle man with history of road traffic accident 1 year back

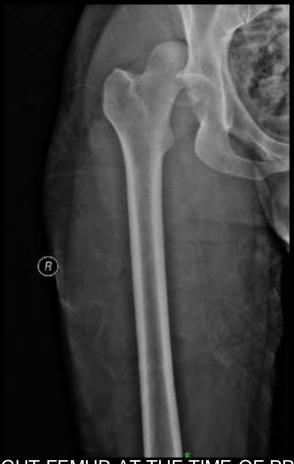

XRAY OF THE RIGHT FEMUR AT THE TIME OF PRESENTATION SHOWING POSTERIOR DISLOCATION OF HIP JOINT AND FEORAL HEAD FRACTURE.

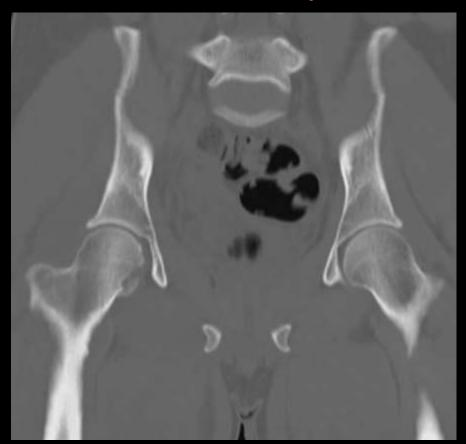

CHECK CT POST CLOSED REDUCTION.

## Persisting pain 1 year later..

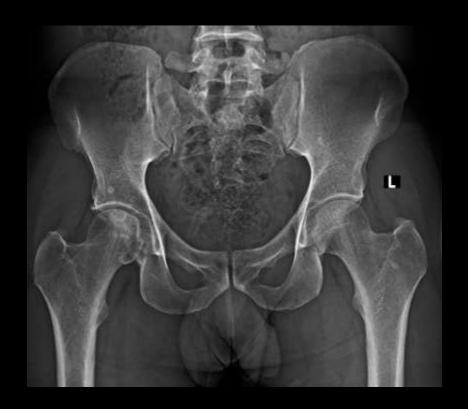

Radiograph pelvis

# Possible diagnosis?