MICOD -09/04/24 Case contributor – Dr. Neeti Ajay Gupta



31 yr old woman (dancer); c/o pain in the region of head of 1st metatarsal

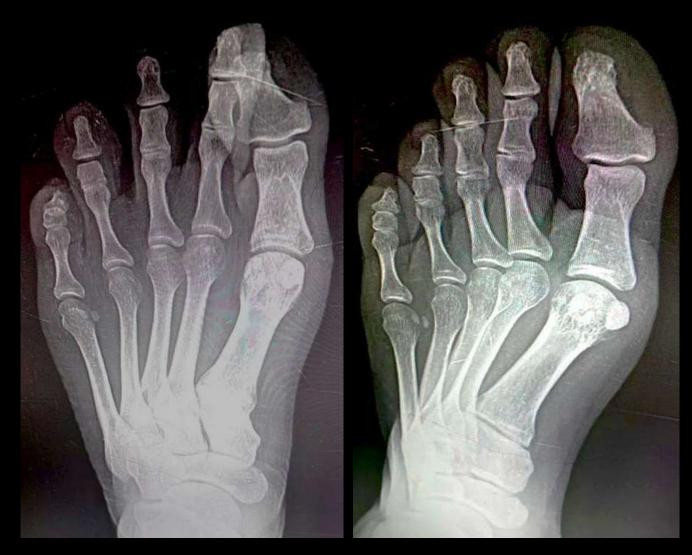

What abnormality do you see on radiographs?

How would you like to evaluate further?