MICOD – 27/02/2024

Case contributor – DR. VIJINDER ARORA

MI-COD

MSS INDIA- Case Of the Day



Case 1a

12-year-old boy with feeling of instability while walking



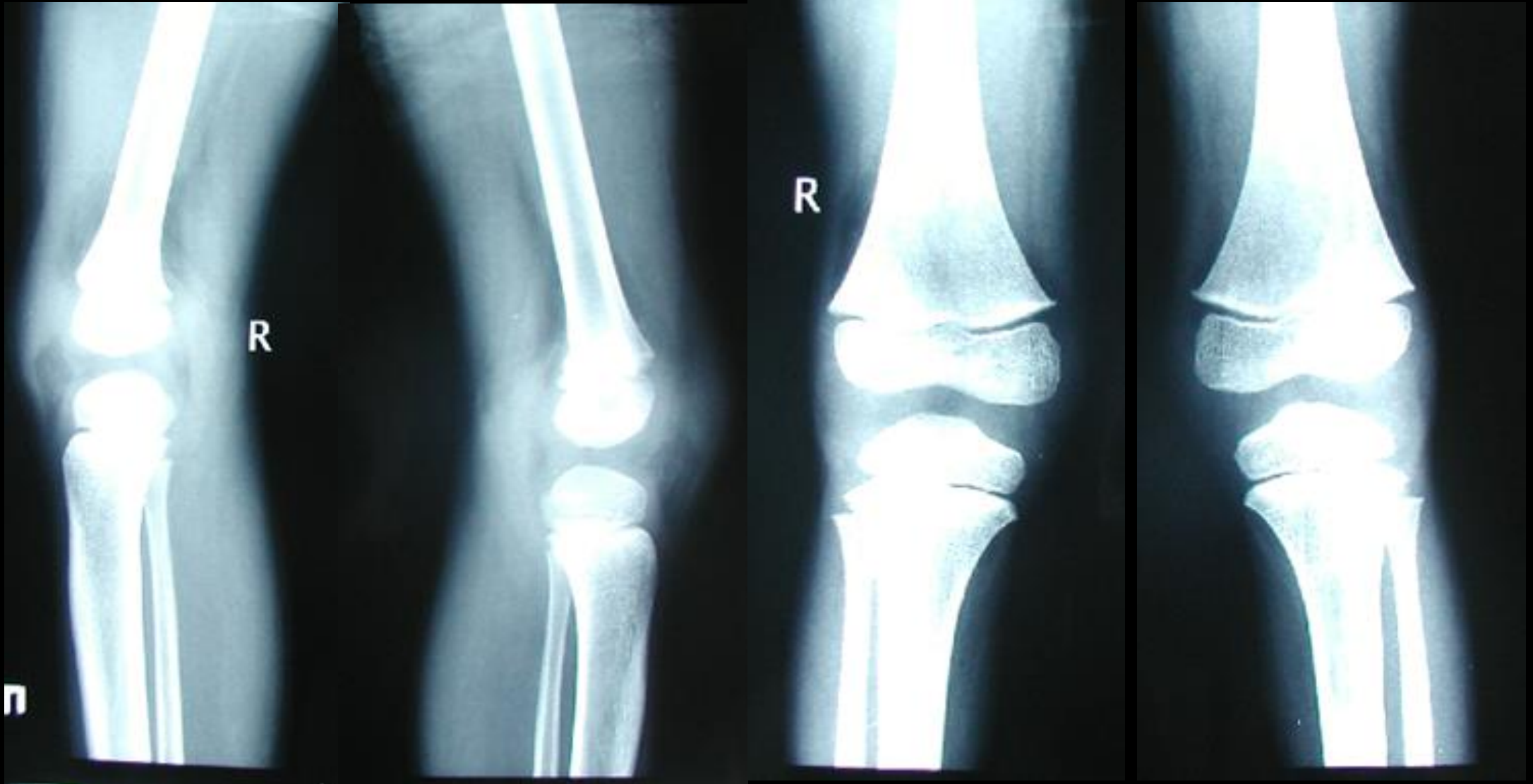

Case 1b

