MICOD - 12/02/2024

Case contributor - Dr. Praveen Kumar Chinniah

MI-COD

MSS INDIA- Case Of the Day



Child with short stature and thoracic kyphosis

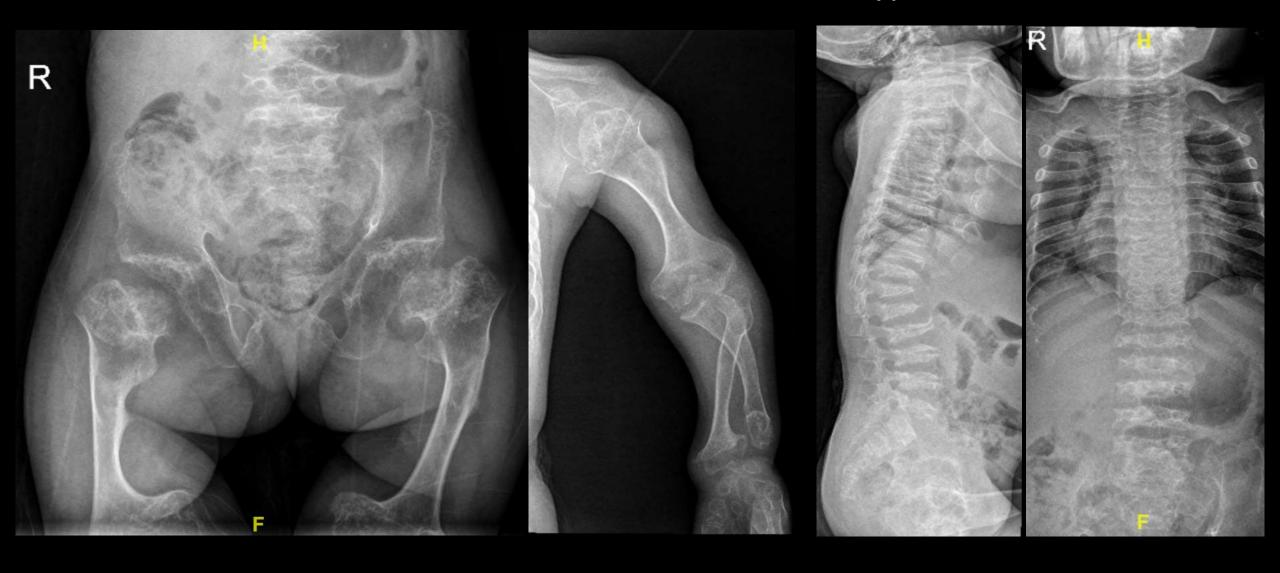

Clue 1



Clue 2



Findings and Diagnosis?