MICOD – 07/02/2024 Case contributor – Dr. Ankit Shah



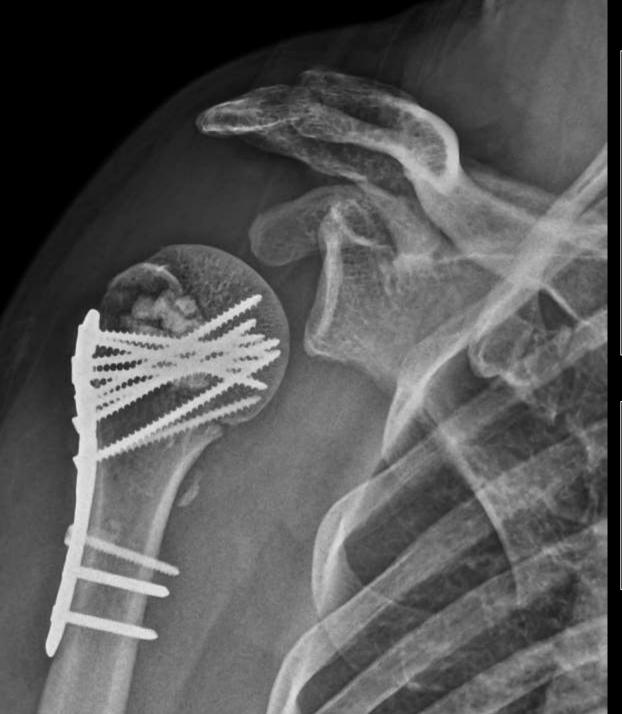

History:

40 yr/M with inability to move

shoulder. The patient was operated 1 month ago for proximal humerus

fracture

<u>Quiz:</u>

- 1. Can you identify the abnormality?
- 2. What are the differential diagnoses?