

MICOD – 05/12/2023

Case contributor – Dr. Drushi Patel

MI-COD

MSS INDIA- Case Of the Day



3 month old presented with arm swelling.
Past h/o treatment for LRTI.



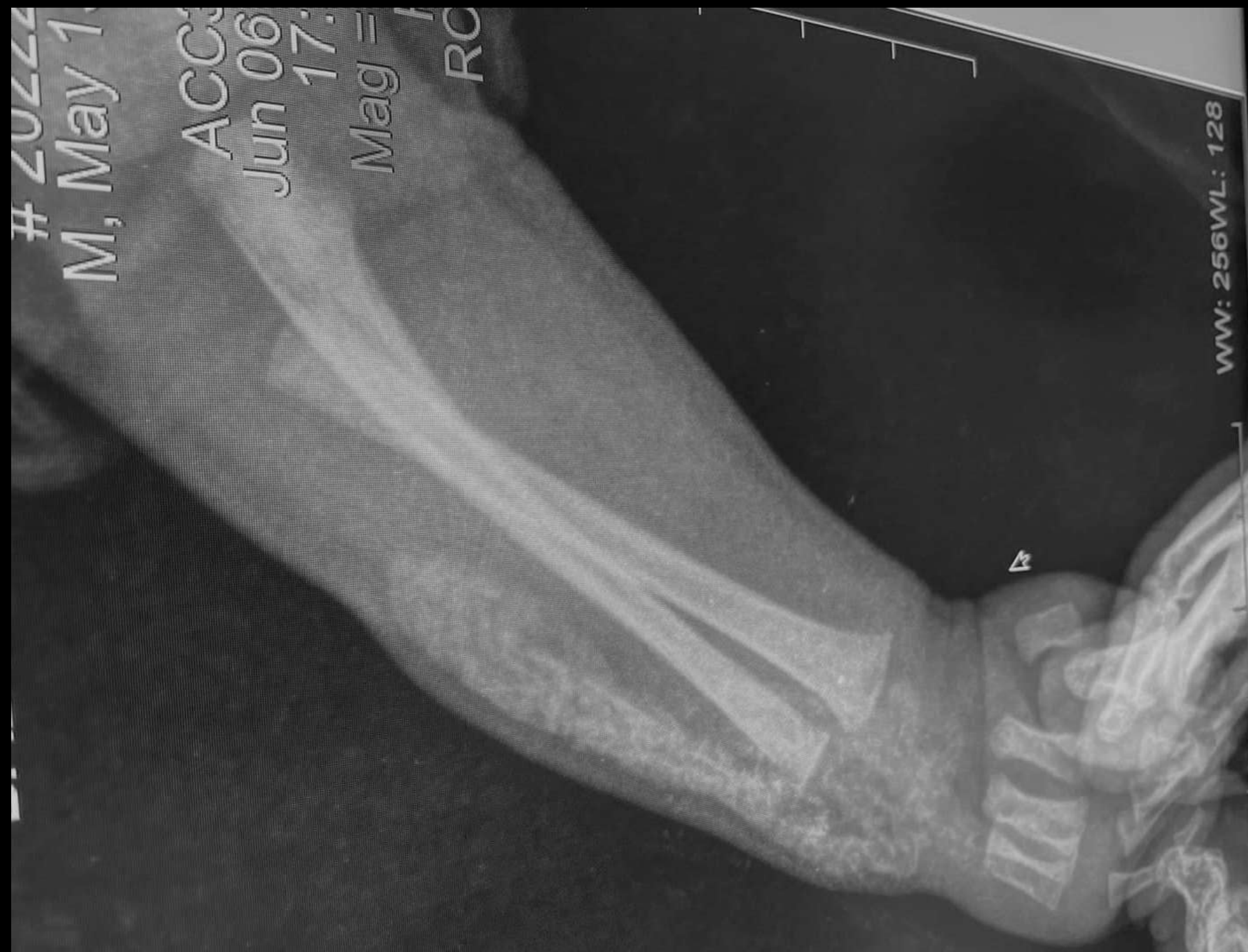

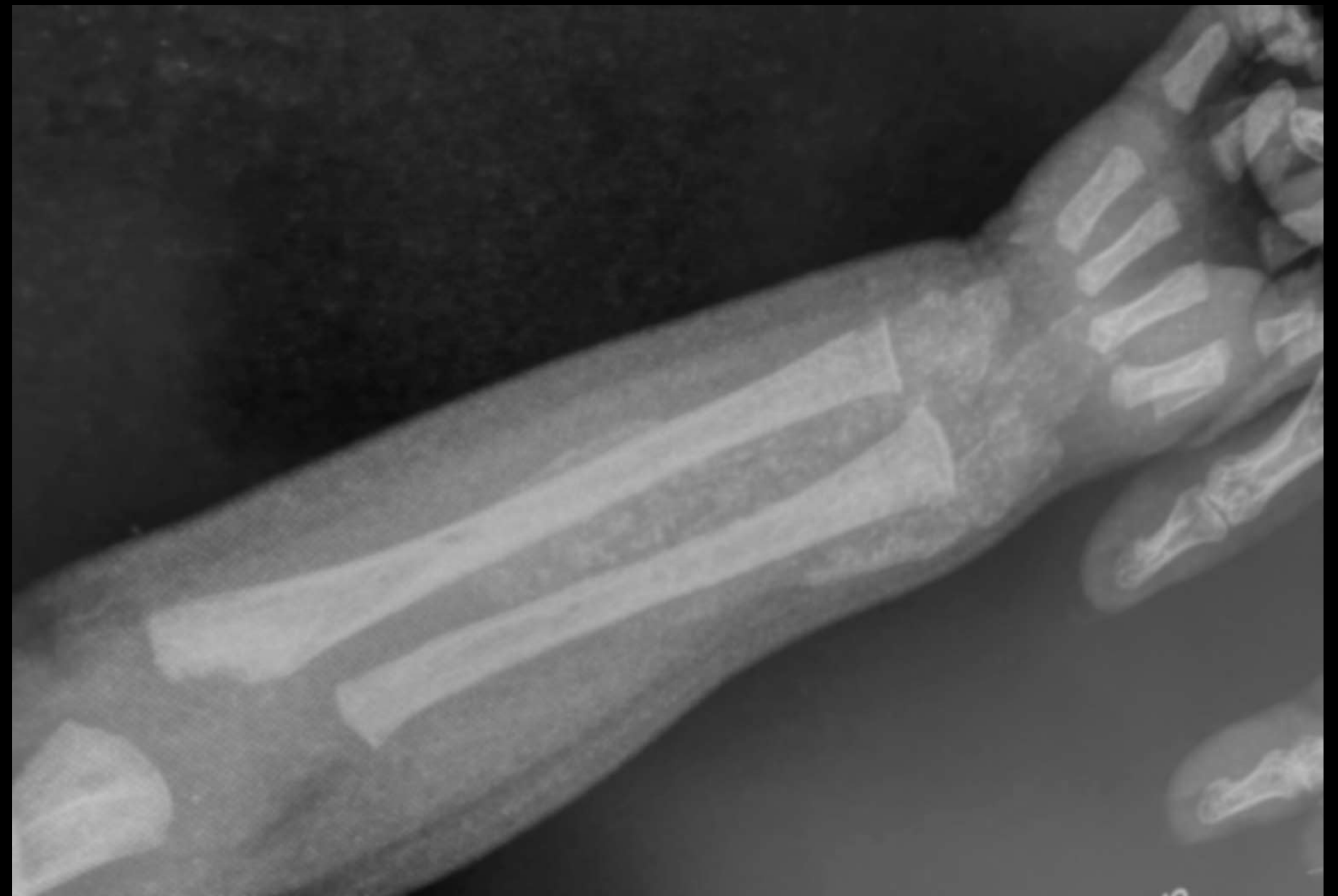

What are the differentials and the diagnosis?