

MICOD -22/08/2023

Case contributor –Dr.Khushboo Pilonia

MI-COD

MSS INDIA- Case Of the Day



70 y farmer with Low back ache

22

HL

t1_tse_sag_320

HD

[Unlink](#)

11 Jun 2022



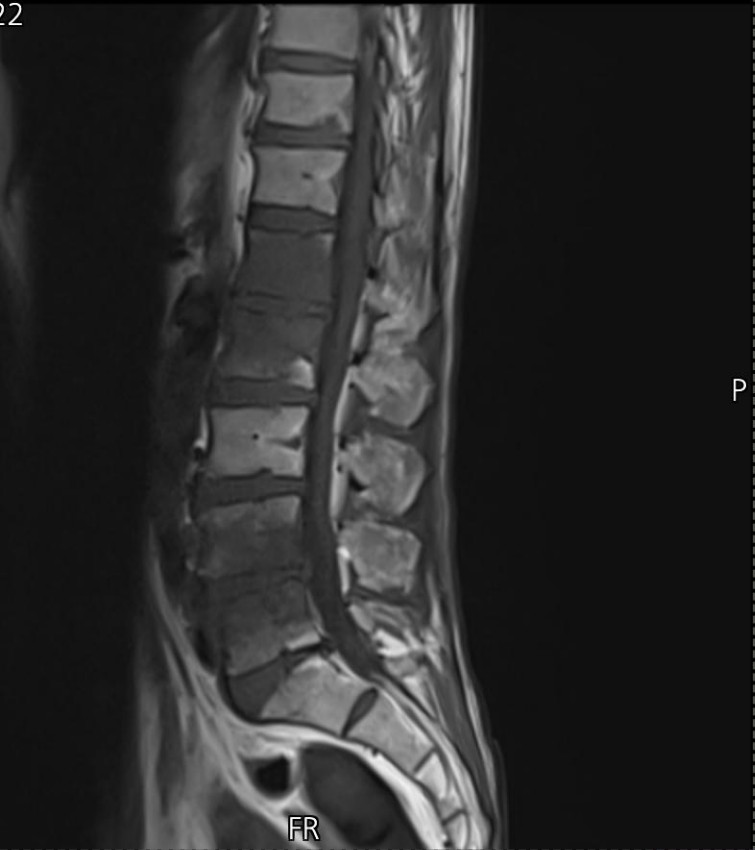

P A

FR

HL

III_t2_tse_sag_p2

HD

[Unlink](#)

11 Jun 2022



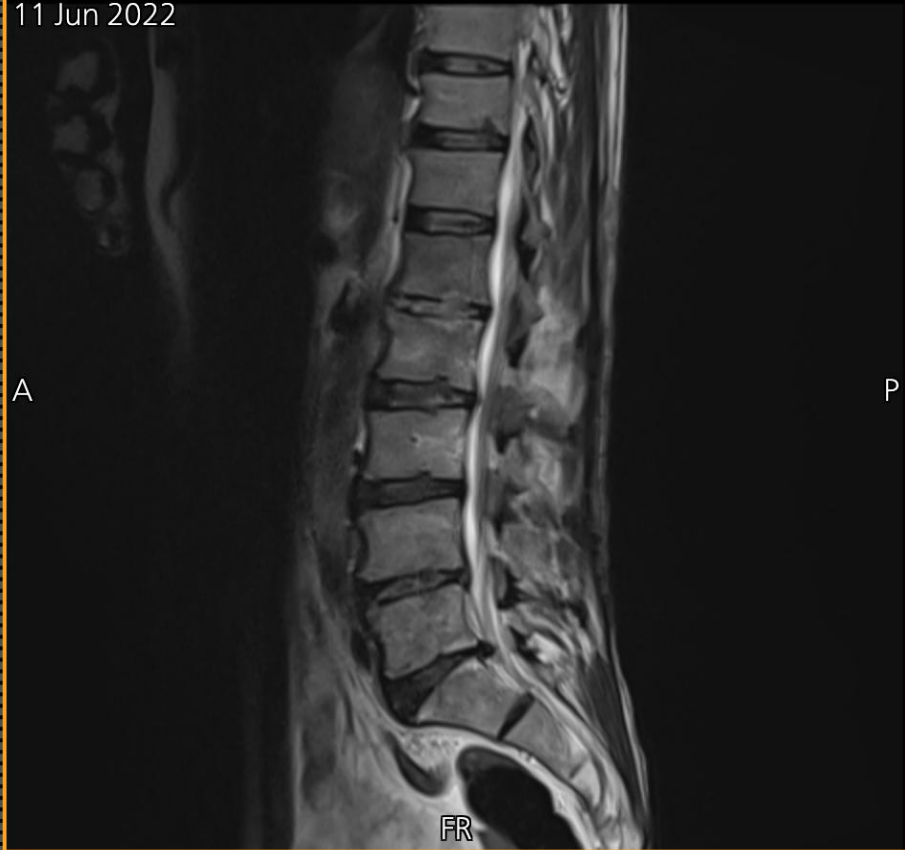

P A

FR

HL

t2_tirm_SAG_p2

HD

[Unlink](#)

11 Jun 2022



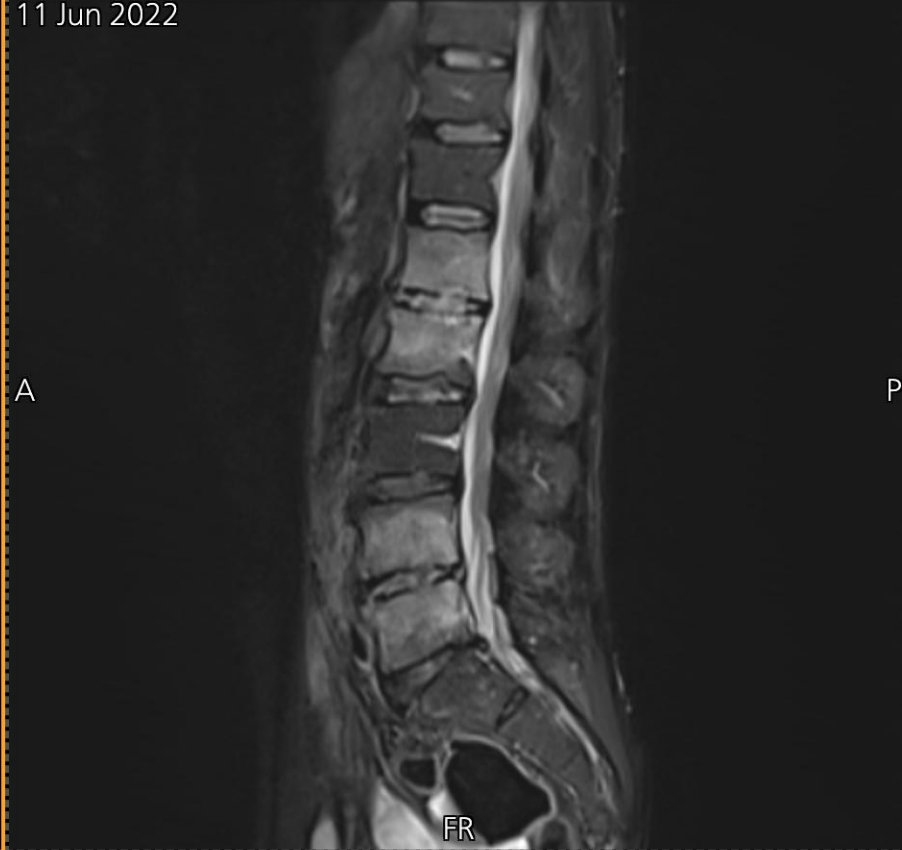

P A

FR

Q1. Diagnosis

Q2. What next?

1. Contrast study
2. Start AKT
3. PETCT
4. Biopsy