## MICOD –05/09/2024 Case contributor – Dr Sagar Tomar

## MI-COD

MSS INDIA- Case Of the Day



• 27 year old female with right hip pain since many months.

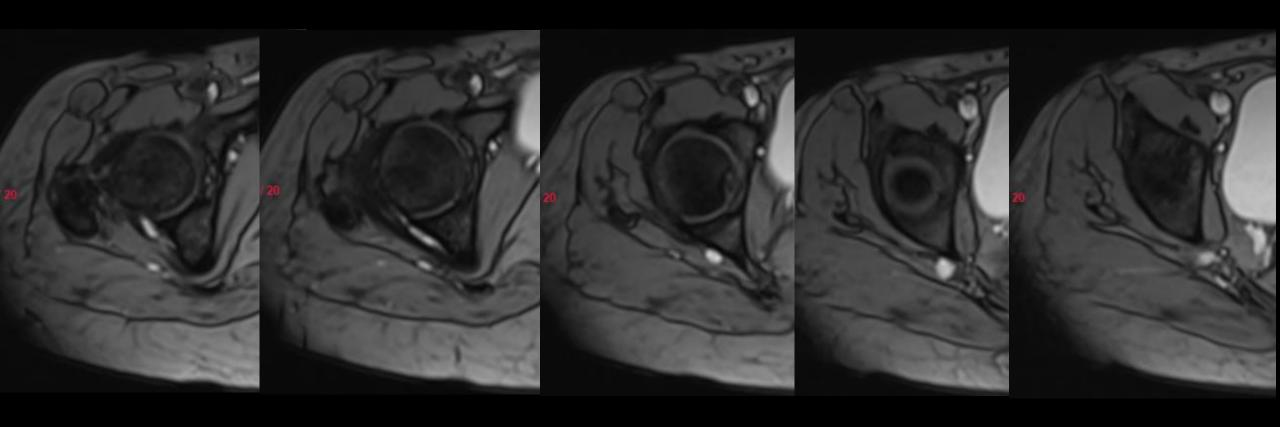

## Additional images

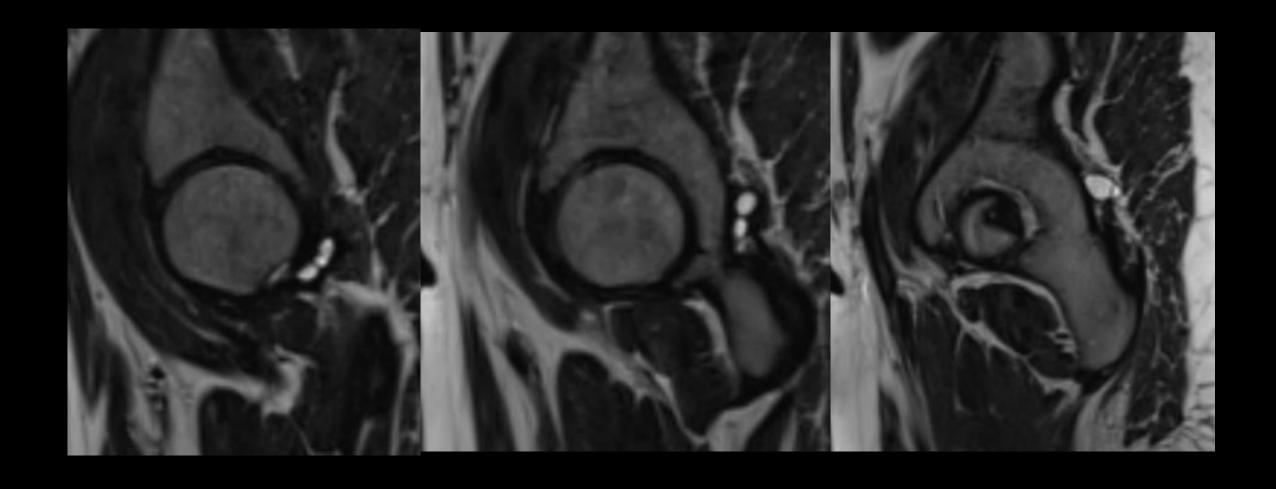

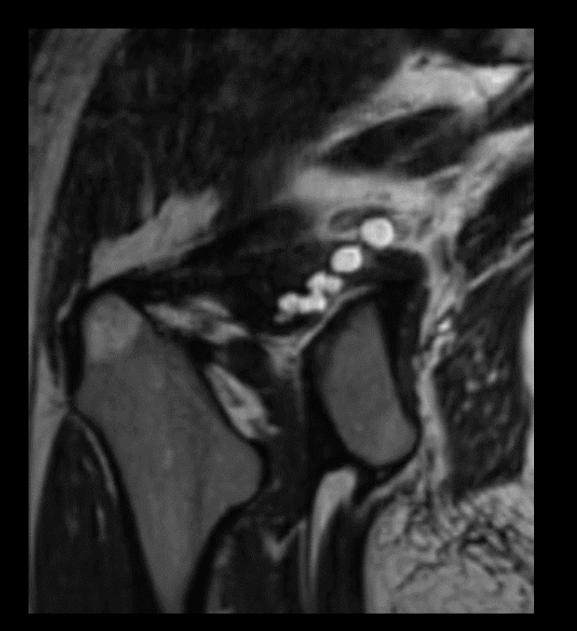

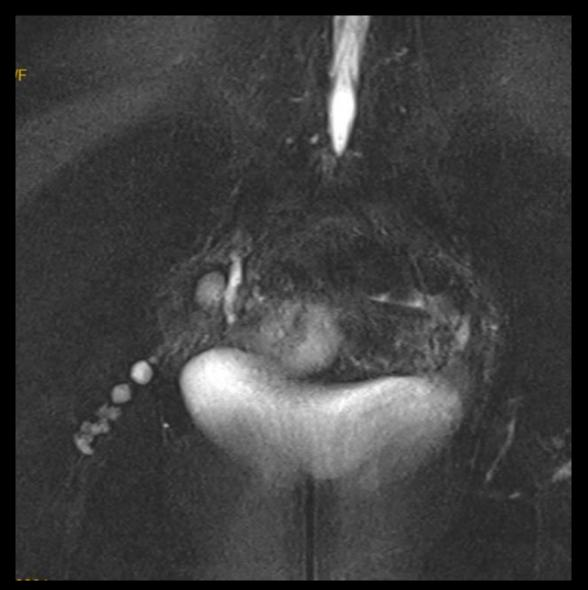



## Intraneural ganglion cyst of articular branch of sciatic nerve

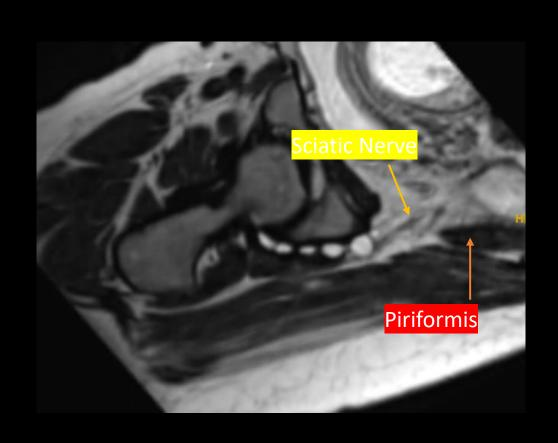

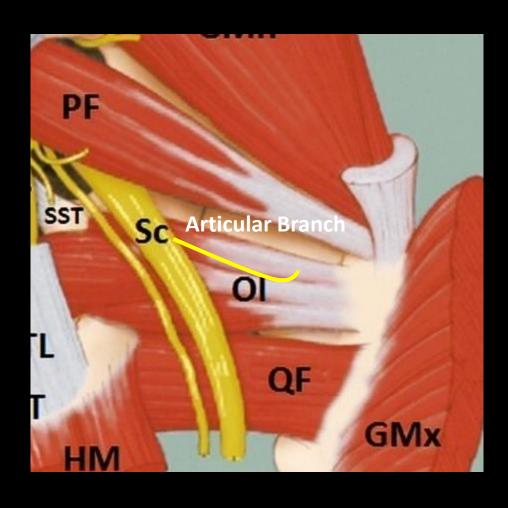

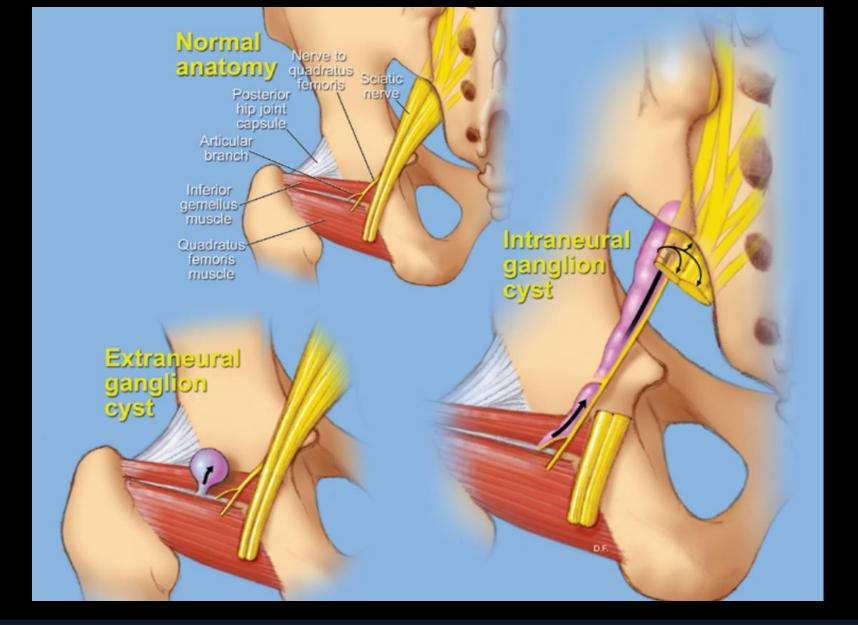

Spinner R, Hébert-Blouin M, Trousdale R et al. Intraneural Ganglia in the Hip and Pelvic Region. JNS. 2009;111(2):317-25.

