MICOD –06/08/2024

Case contributor – Dr. Harun Gupta

MI-COD

MSS INDIA- Case Of the Day



SPOT
DIAGNOSIS :
How many spurs
are seen in the
calcaneum ??





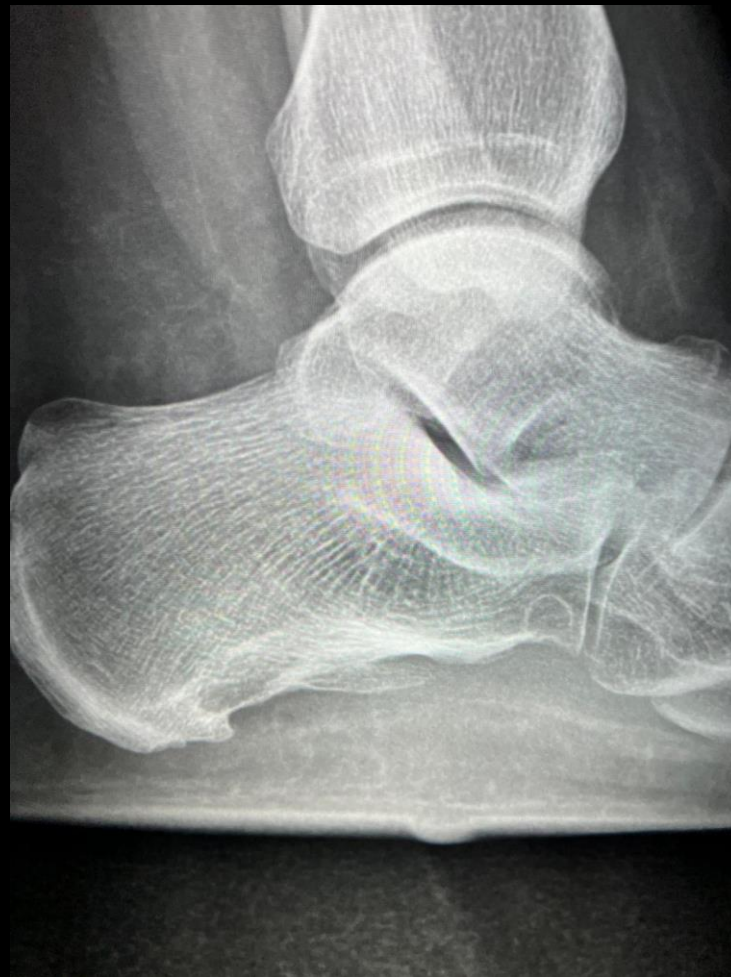

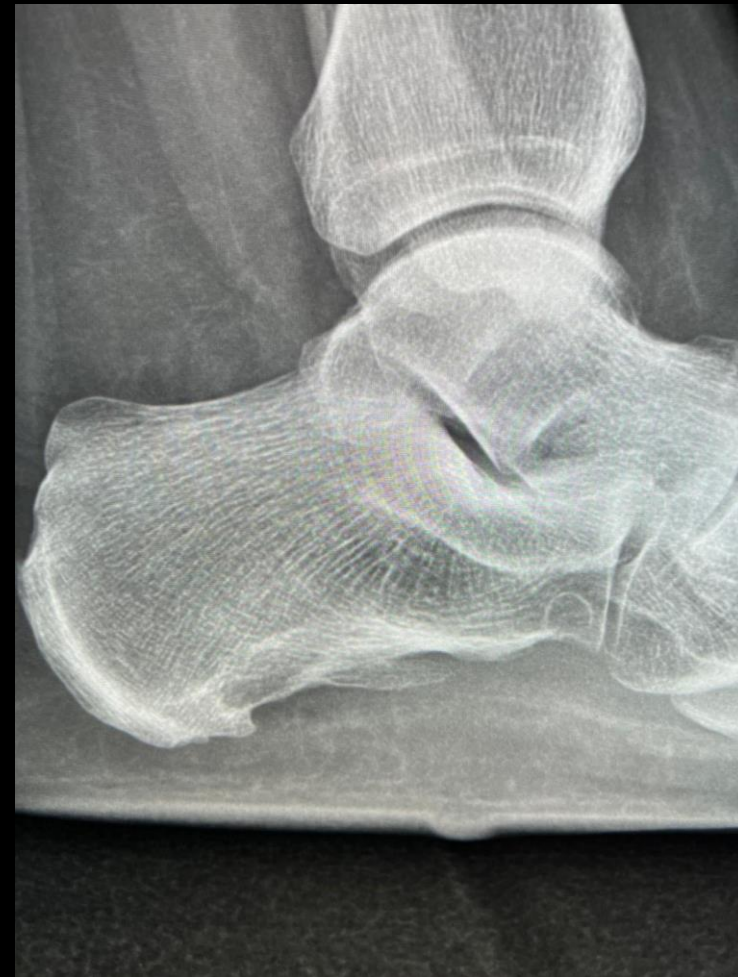

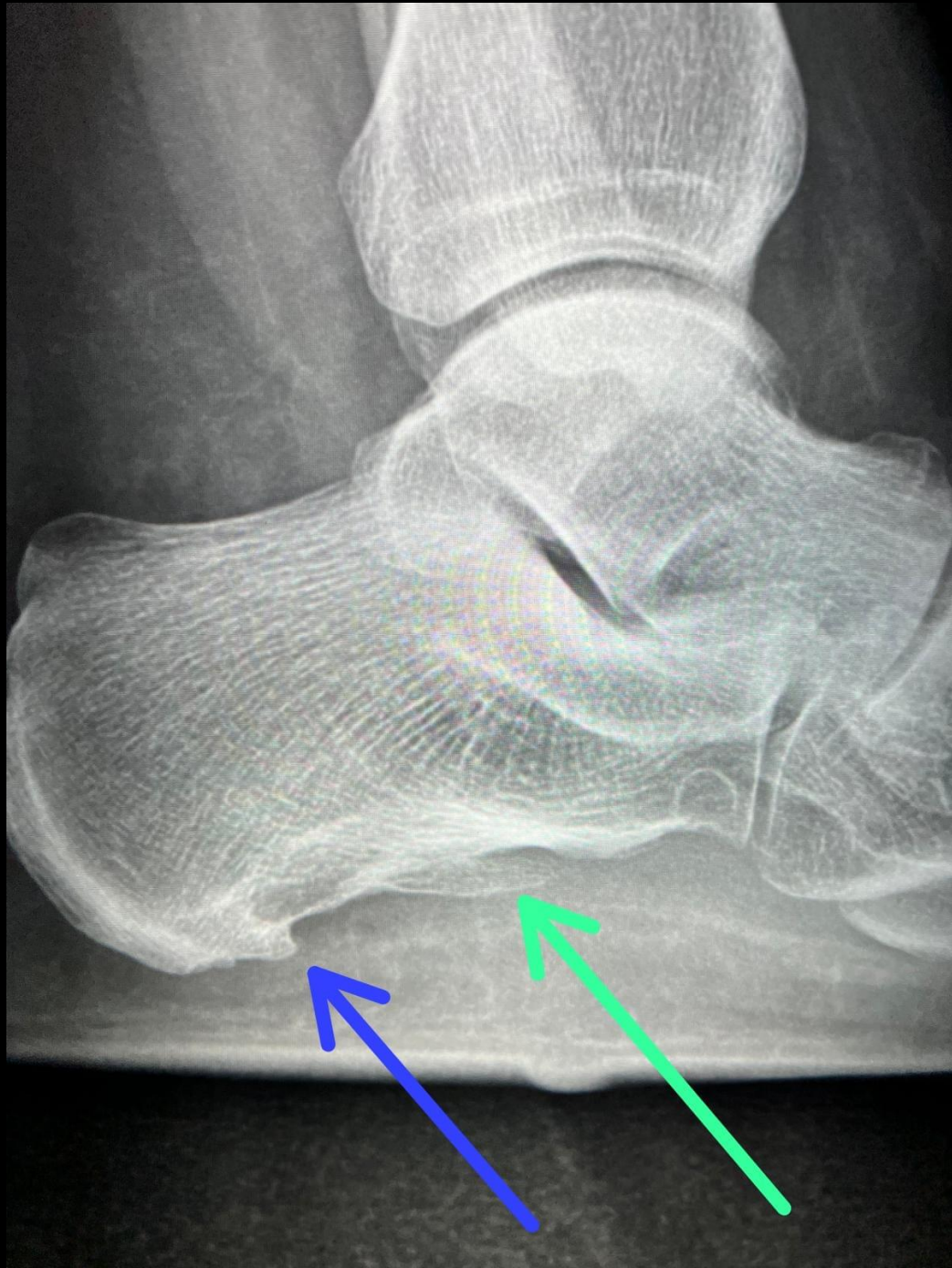

BLUE ARROW : spur at calcaneal attachment of plantar fascia.

GREEN ARROW : spur at calcaneal attachment of long plantar ligament.