MICOD -08/04/24 Case contributor – Dr Vaishali Upadhyaya



Diagnosis ?

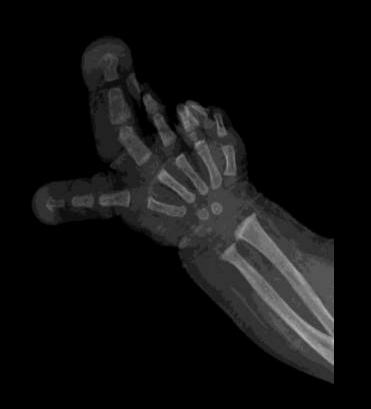

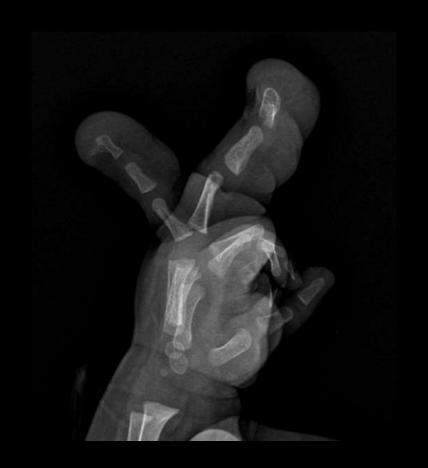

Diagnosis: Macrodystrophia lipomatosa

Rare congenital cause of limb gigantism

Hamartomatous proliferation of fibrofatty tissue which can involve single or multiple digits or entire limb

Can present between neonatal period to late adulthood

Growth plateaus at puberty

Most frequent along median nerve distribution in upper extremity and plantar nerve distribution in lower extremity