MICOD -01/04/24

Case contributor – Dr. Harun Gupta(MSK teaching room)



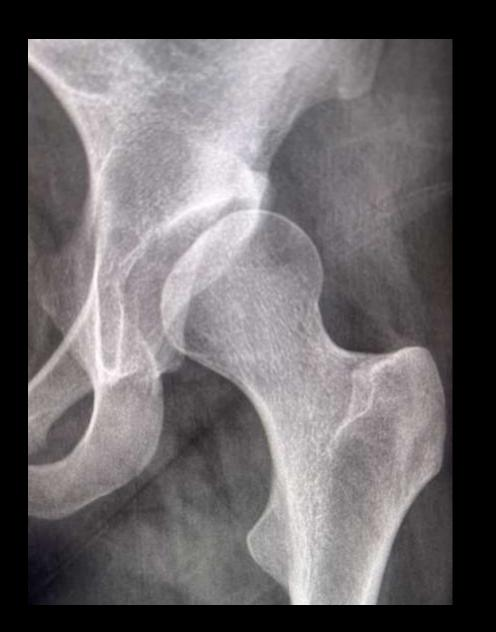

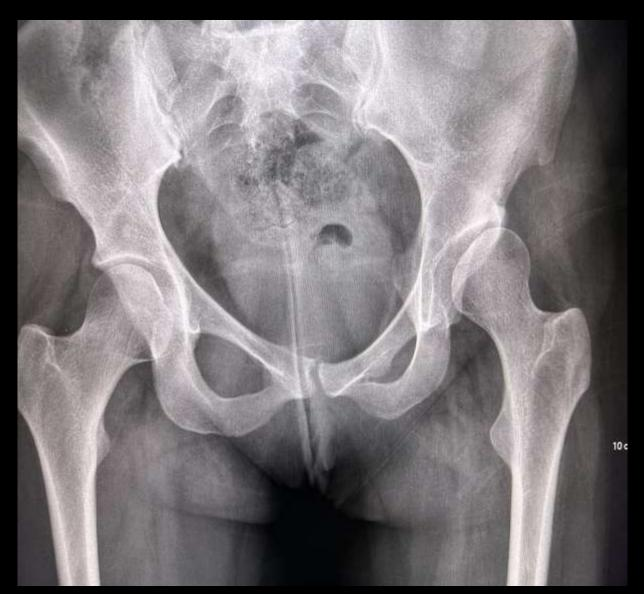

• 25 year old female,

Complains of left hip pain.

Findings????

THE ABOVE CASE SHOWS PRESENCE OF DYSPLASTIC LEFT HIP

- -Shallow acetabulum
- -coxa valga
- -Acetabular retroversion —crossover sign normally at the top of left hip joint (posterior Wall >anterior wall).
- -Secondary OA changes

ANOTHER CASE

