

MICOD -19/03/2024

Case contributor – Dr. Jinu C Soman

MI-COD

MSS INDIA- Case Of the Day



48 yr old female with non healing ulcers in lower limbs. On evaluation with radiographs





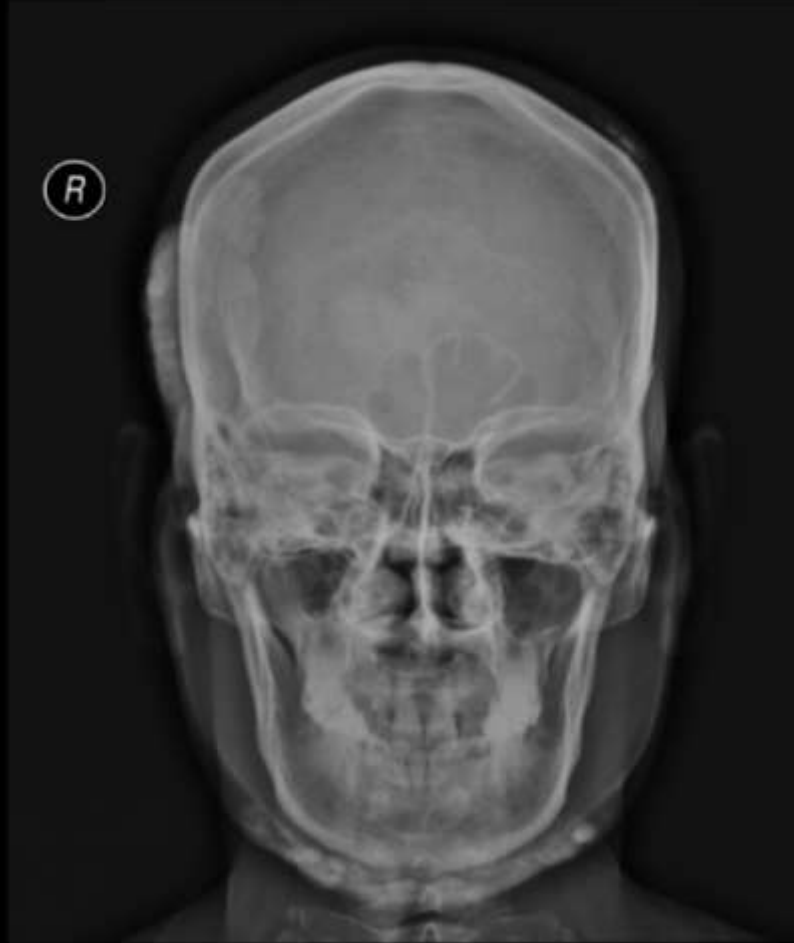

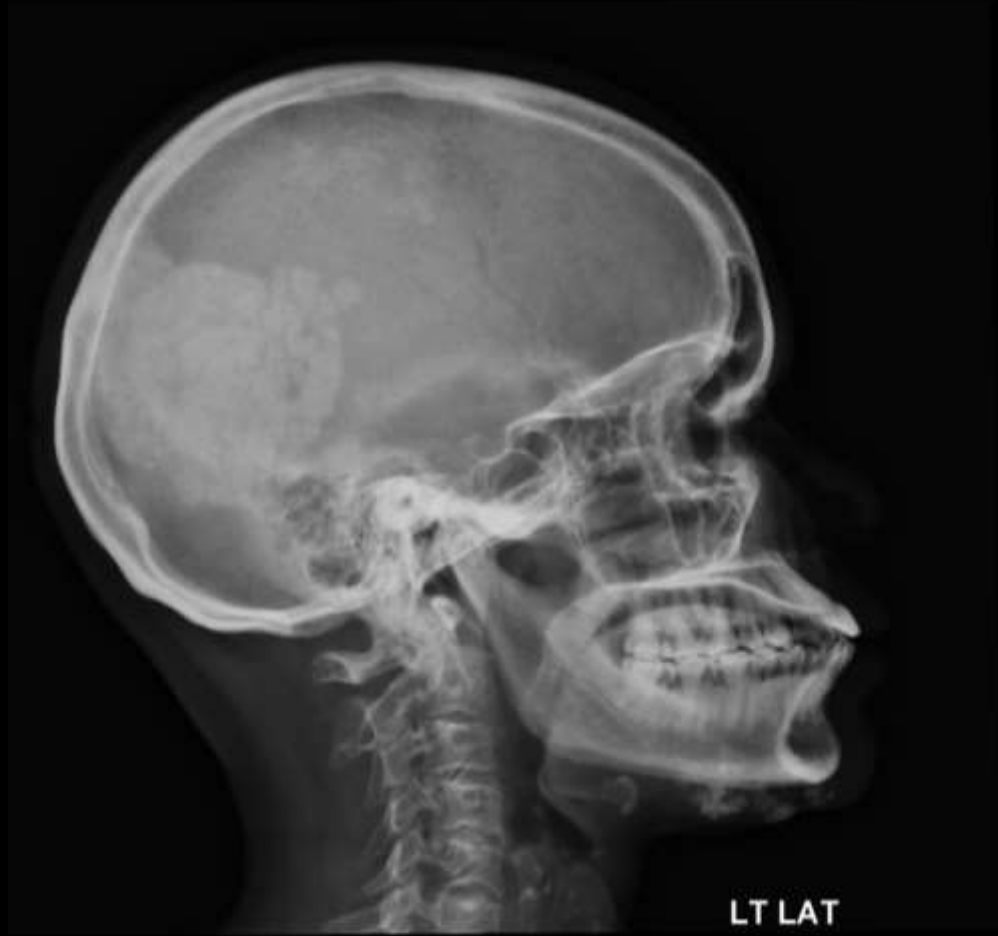

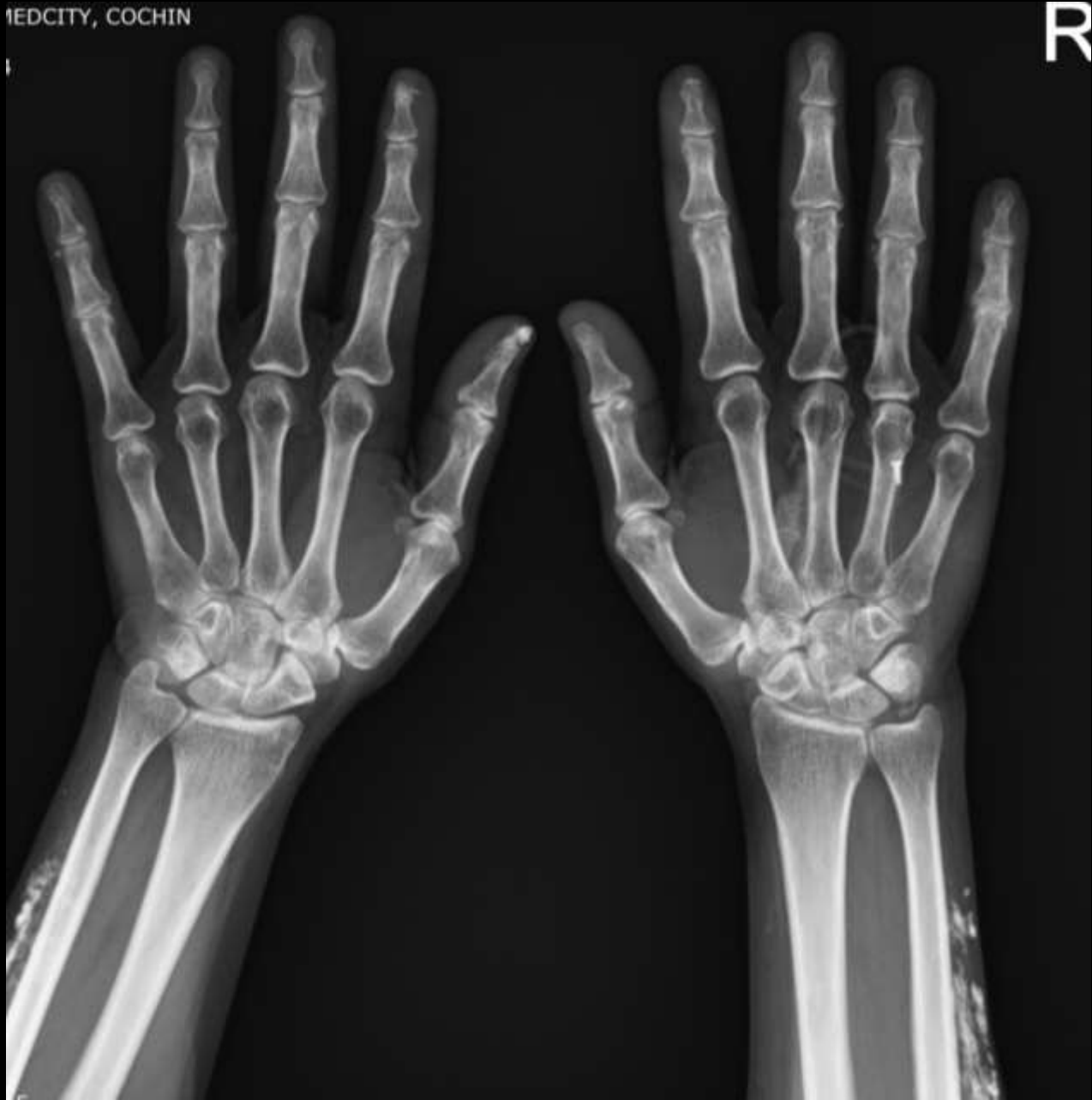

Scleroderma

- Acro-osteolysis- left index finger
- Terminal phalanx sclerosis- left thumb
- Scalp and peri-mandibular calcinosis
- Bilateral distal forearm calcinosis