

MICOD – 11/03/2024

Case contributor – Dr. Jinu C Soman

MI-COD

MSS INDIA- Case Of the Day



Diagnosis?



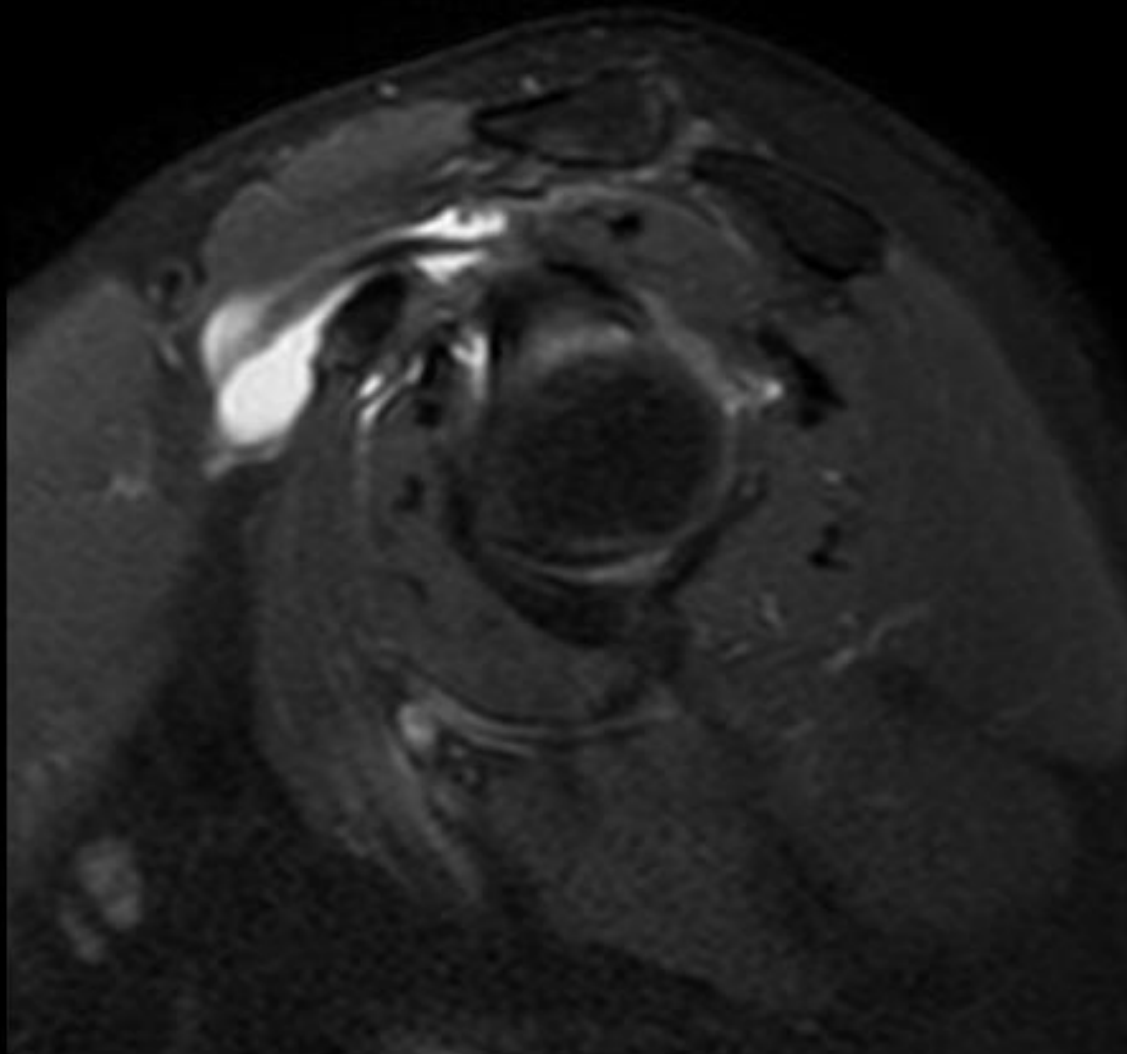

8
76



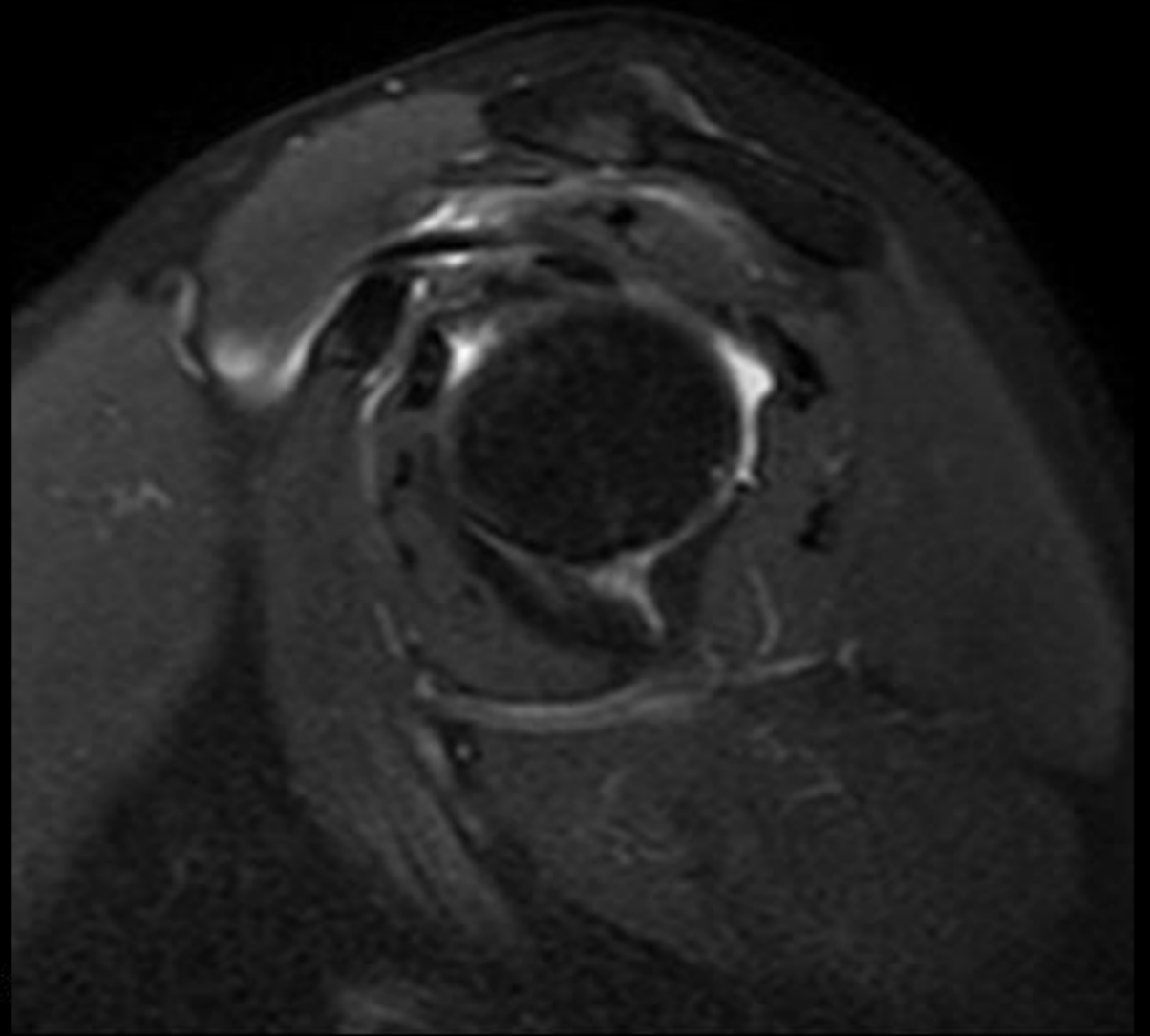

Anomalous Pectoralis minor insertion

Pect minor tendon

supraspinatus

Coracoid process

Pect minor tendon

supraspinatus

Coracoid process

Anomalous Pectoralis minor insertion

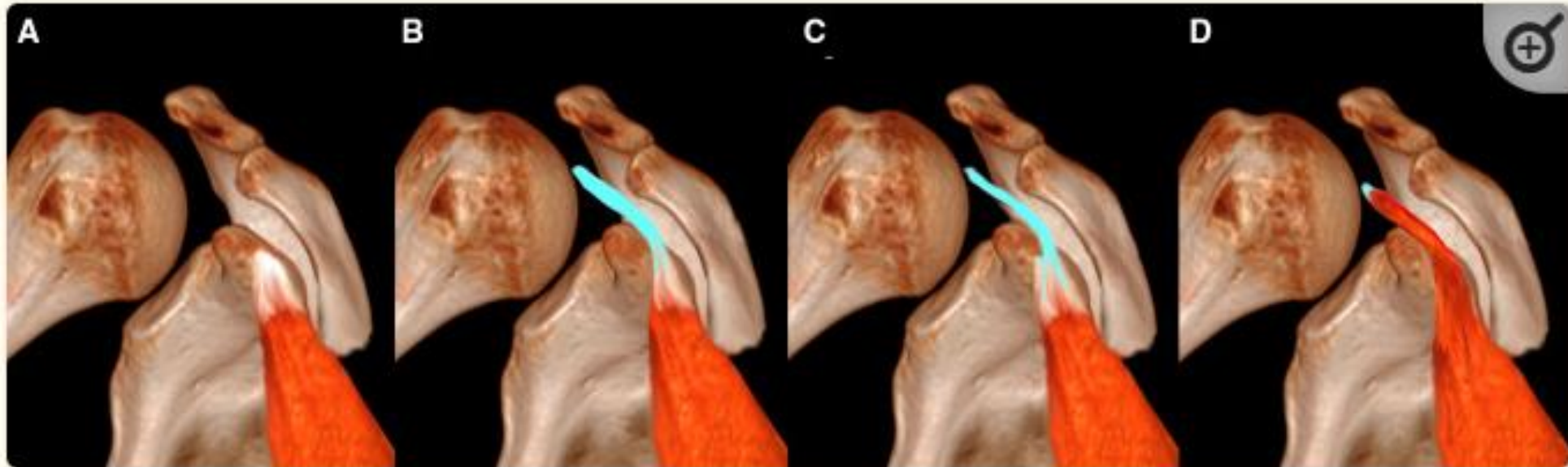

Fig. 3

Schematic representation of PMi variants according to Le Double. **a** Normal insertion. **b** Type I. The complete tendon runs over the coracoid process and be inserted at different places. **c** Type II. Only the aberrant part of the tendon runs over the coracoid process. **d** Type III. The whole muscle runs over the coracoid process