MICOD – 01/03/2024 Case contributor – Dr. Rakhee Kumar Paruchuri

MI-COD

MSS INDIA- Case Of the Day



H/O fall with pain in the shoulder

Im: 1/1 Se: 2

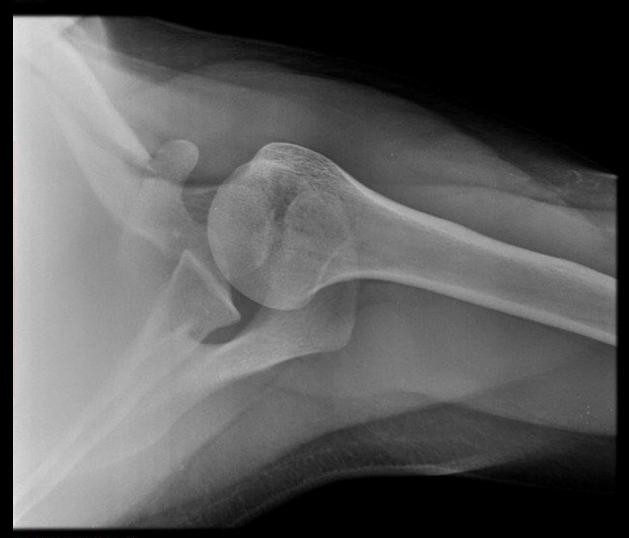

WL: 128 WW: 256 [D]

Fracture right clavicle

Explaining why it is important to trace skin subcutaneous fat lines

