

MICOD – 16/01/2024

Case contributor – Dr. Harun Gupta (MSK Teaching Room)

# MI-COD

MSS INDIA- Case Of the Day



39 Yrs Female



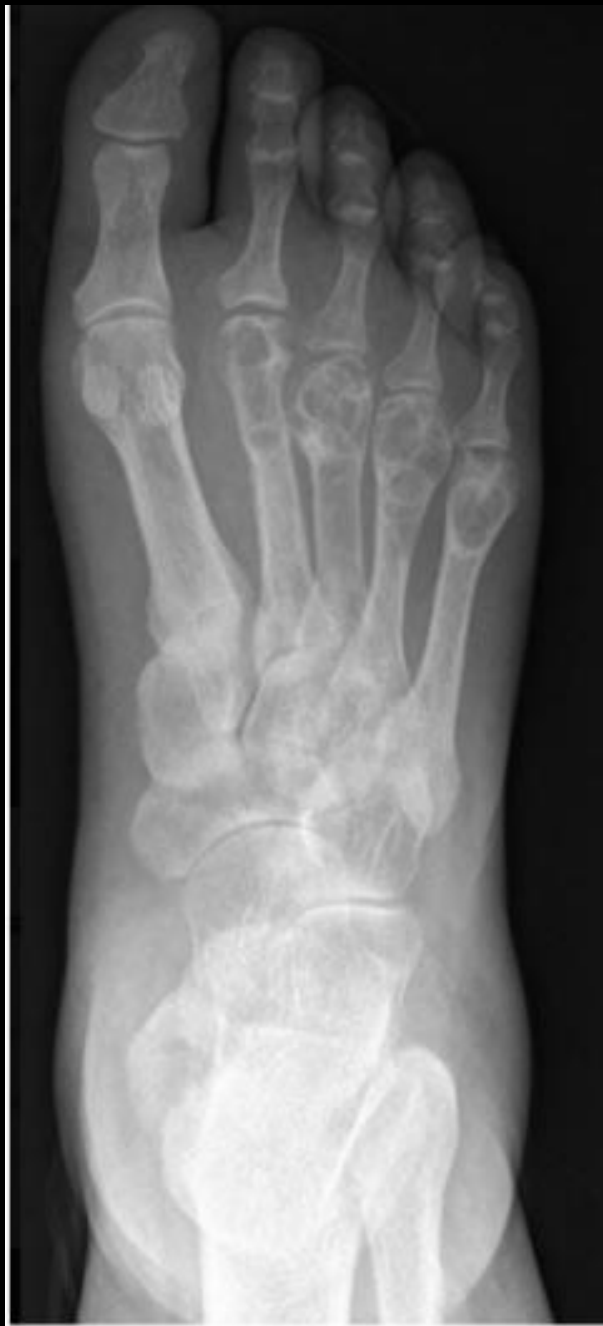

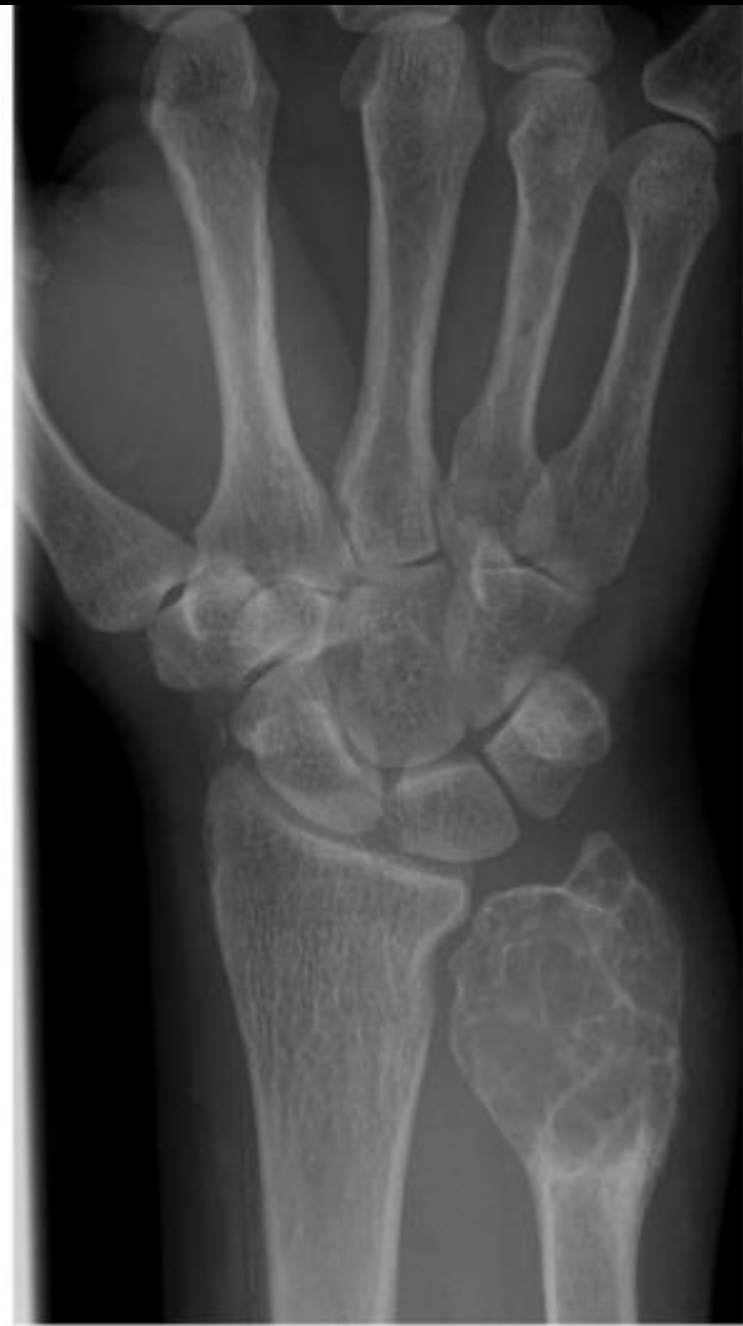

# ANS 39Y F TERTIARY HYPERPARATHYROIDISM

