

MICOD – 01/01/2024

Case contributor – Dr. Harun Gupta (MSK Teaching Room)

MI-COD

MSS INDIA- Case Of the Day



56 yr old
Hindfoot pain





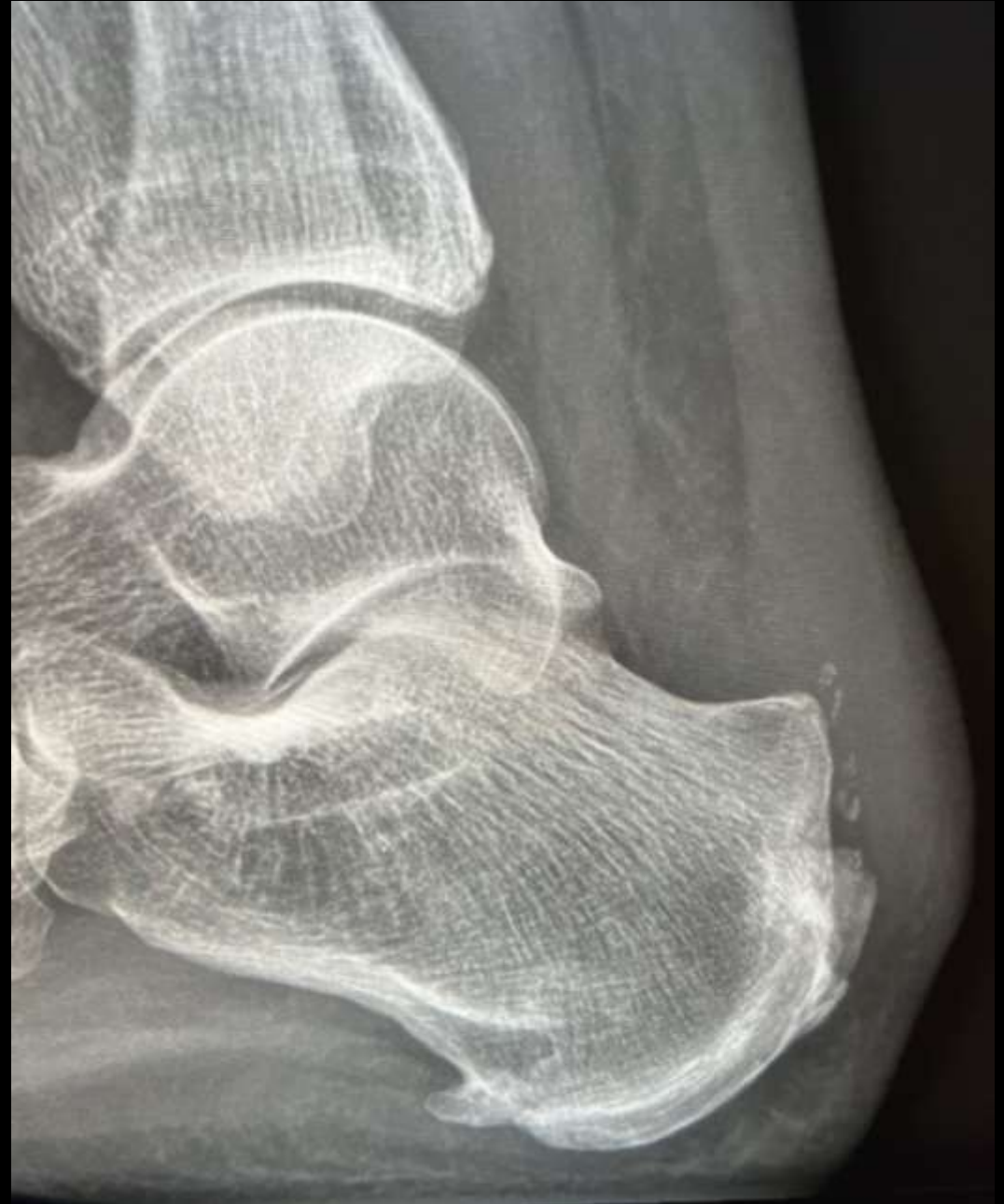

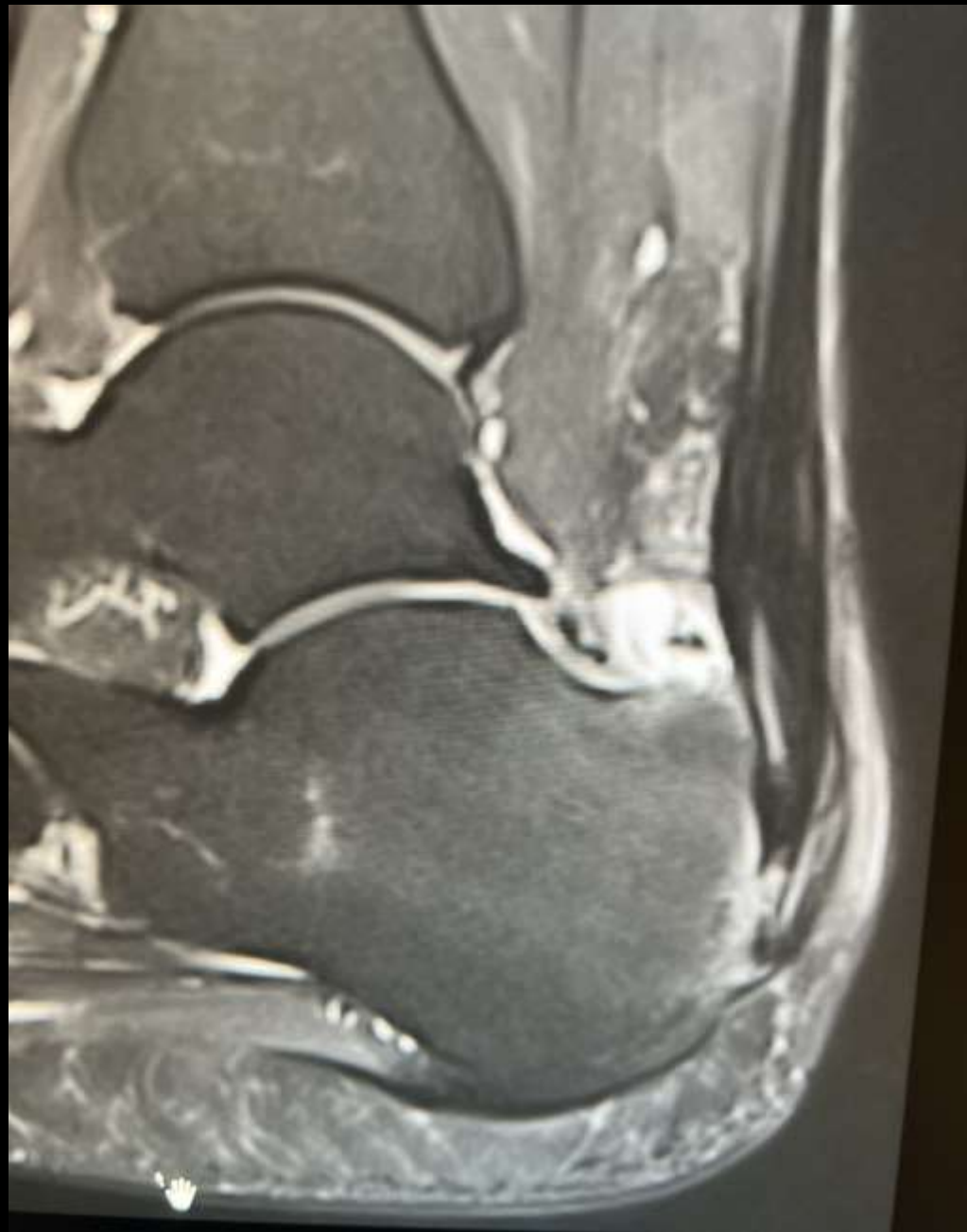

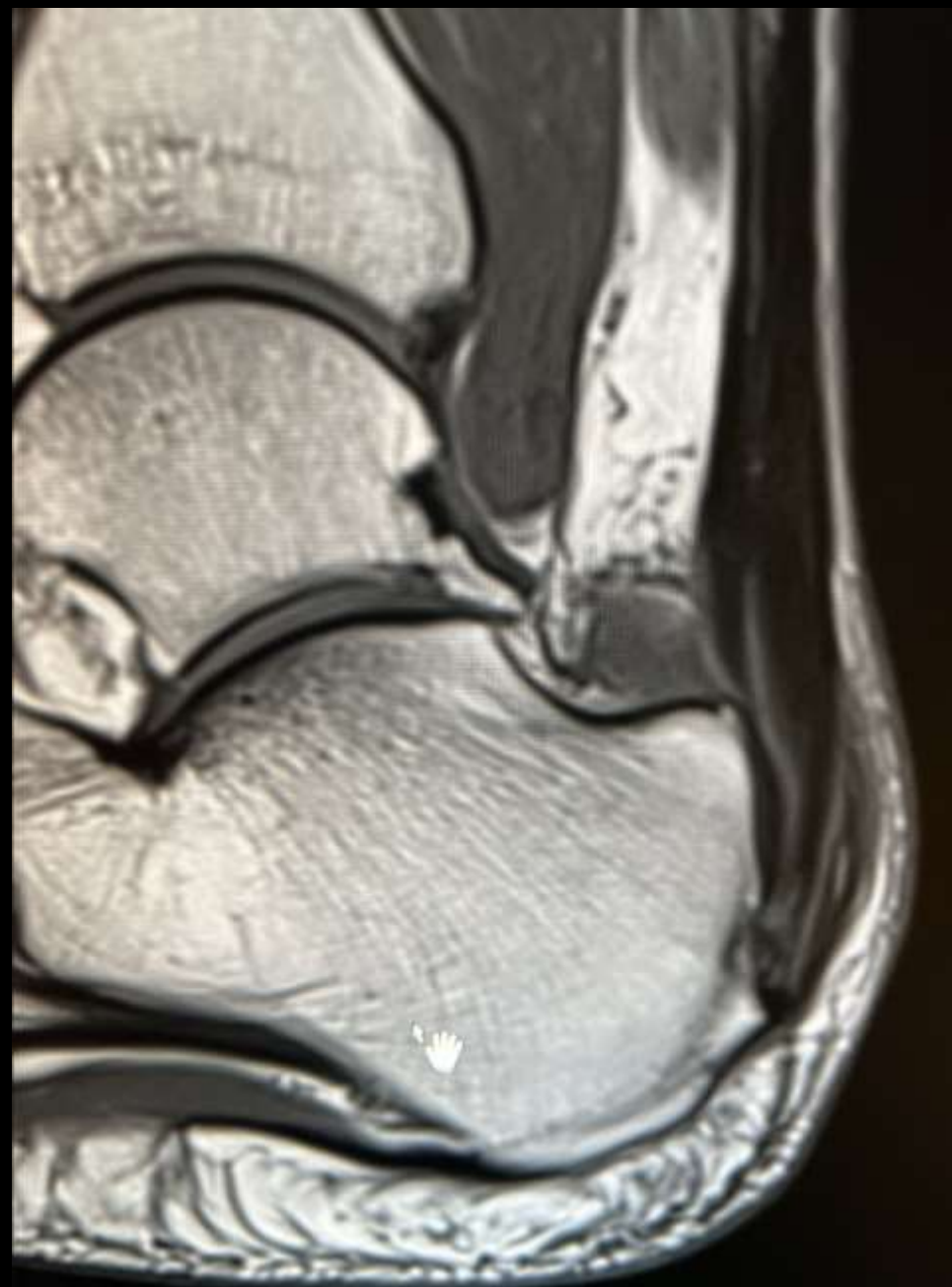

Answer

Insertional Achilles tendinopathy

- Haglunds
- Insertional achilles tendon thickening, interstitial changes and minor calcification
- Calcaneal enthesal oedema
- Retrocalcaneal bursitis / retroachilles bursitis

- Plantar calcaneal spur