

MICOD – 29/12/2023

Case contributor – Dr. Ravinder Kaur

MI-COD

MSS INDIA- Case Of the Day



37Y old male c/o right wrist pain with restricted ROM





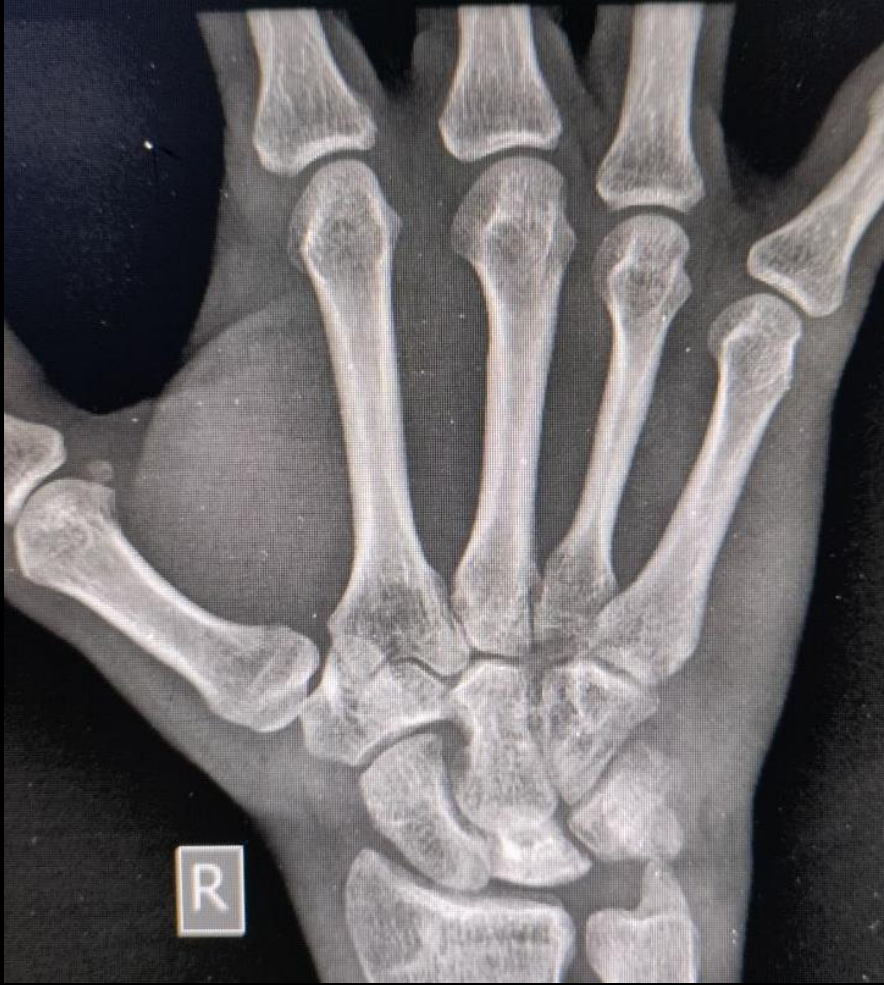

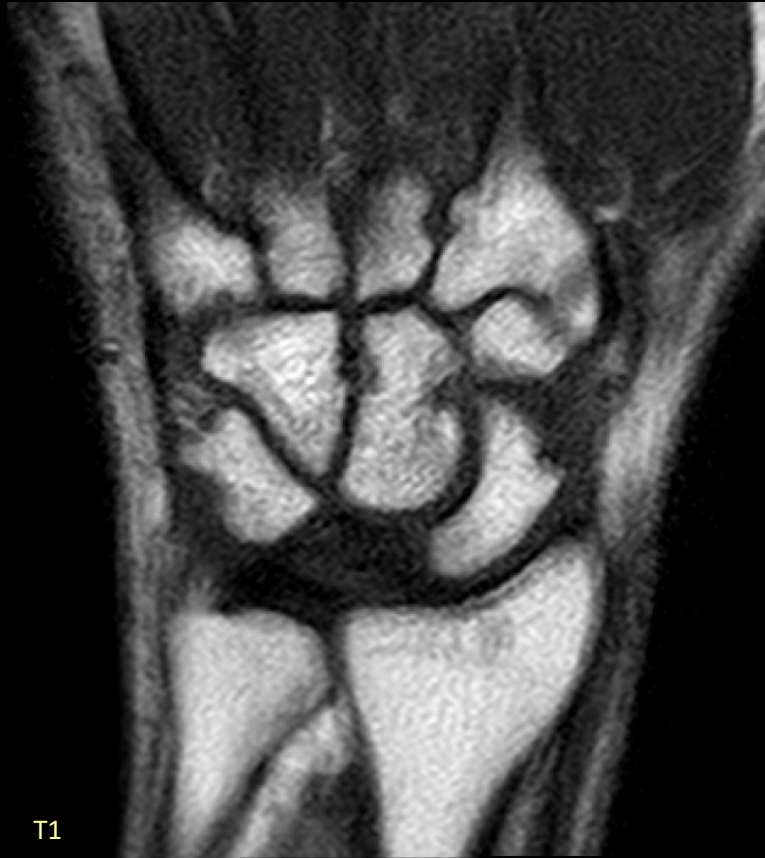

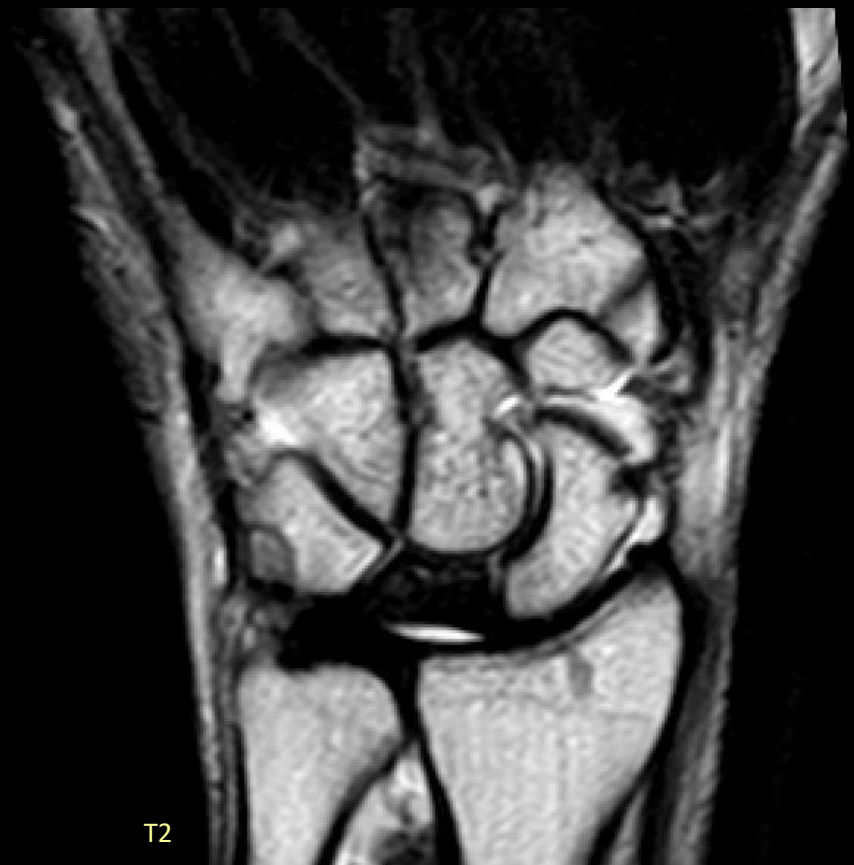

Diagnosis: Kienbock disease with
negative ulnar variance