

MICOD – 13/12/2023

Case contributor – Dr. Shaafiya Ashraf

# MI-COD

MSS INDIA- Case Of the Day



- 30Yr/M
- C/O knee pain and occasional locking
- No history of trauma



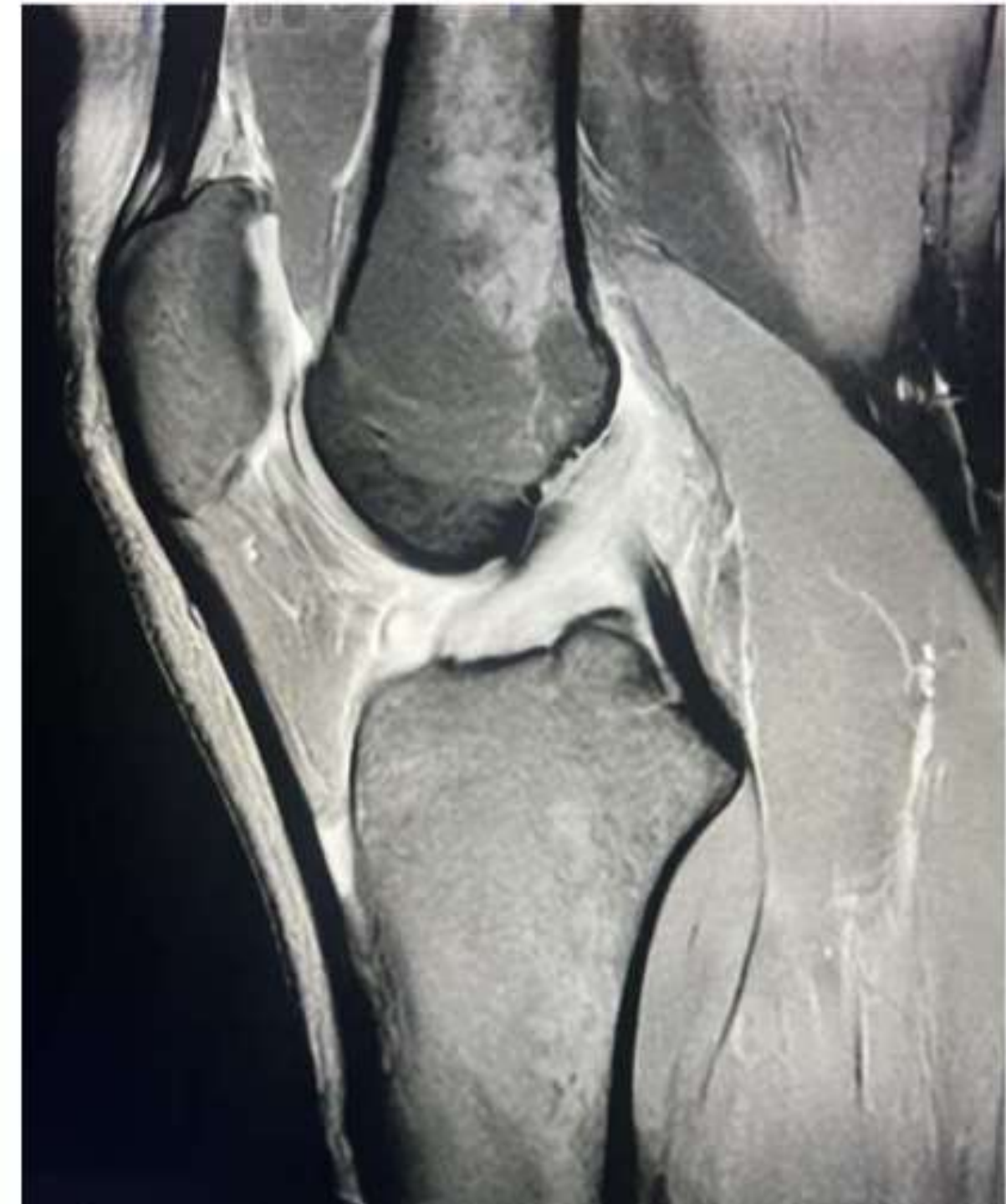

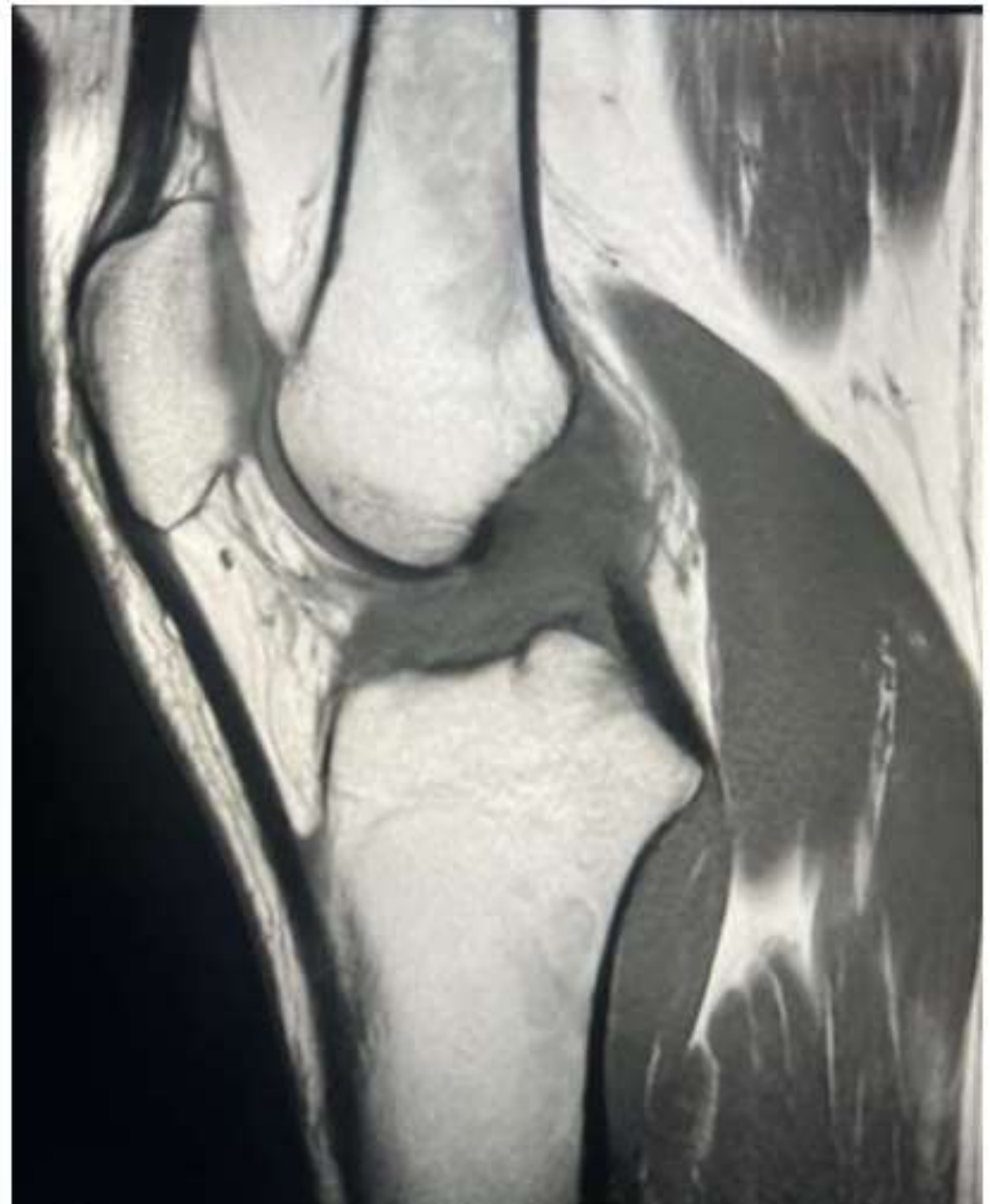

Myxoid degeneration of ACL  
Celery Stalk Sign