MICOD - 12/12/2023

Case contributor – Dr. Harun Gupta (MSK Teaching Room)

MI-COD

MSS INDIA- Case Of the Day



32 yr M Shoulder pain

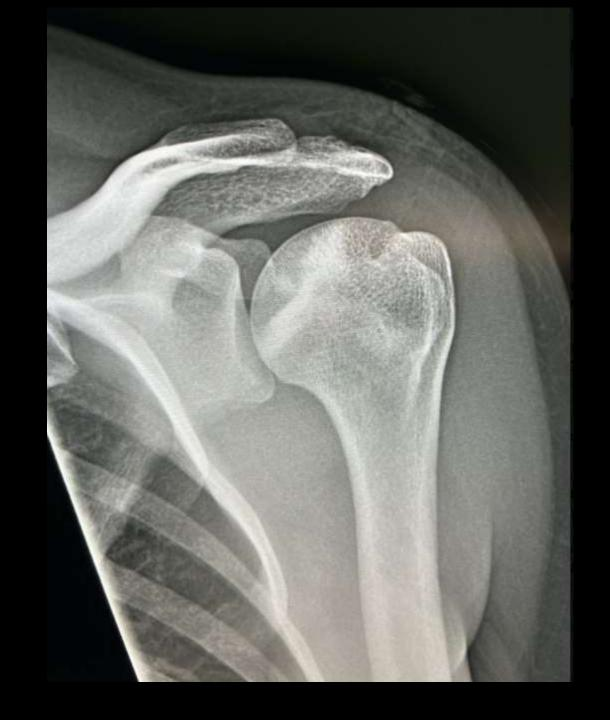

Answer
Bilateral shoulder AVN
Different stages

Think Etiology – Sickle cell disease in this case

