### MICOD – 05/12/2023 Case contributor – Dr. Drushi Patel

## MI-COD

MSS INDIA- Case Of the Day



# 3 month old presented with arm swelling. Past h/o treatment for LRTI.

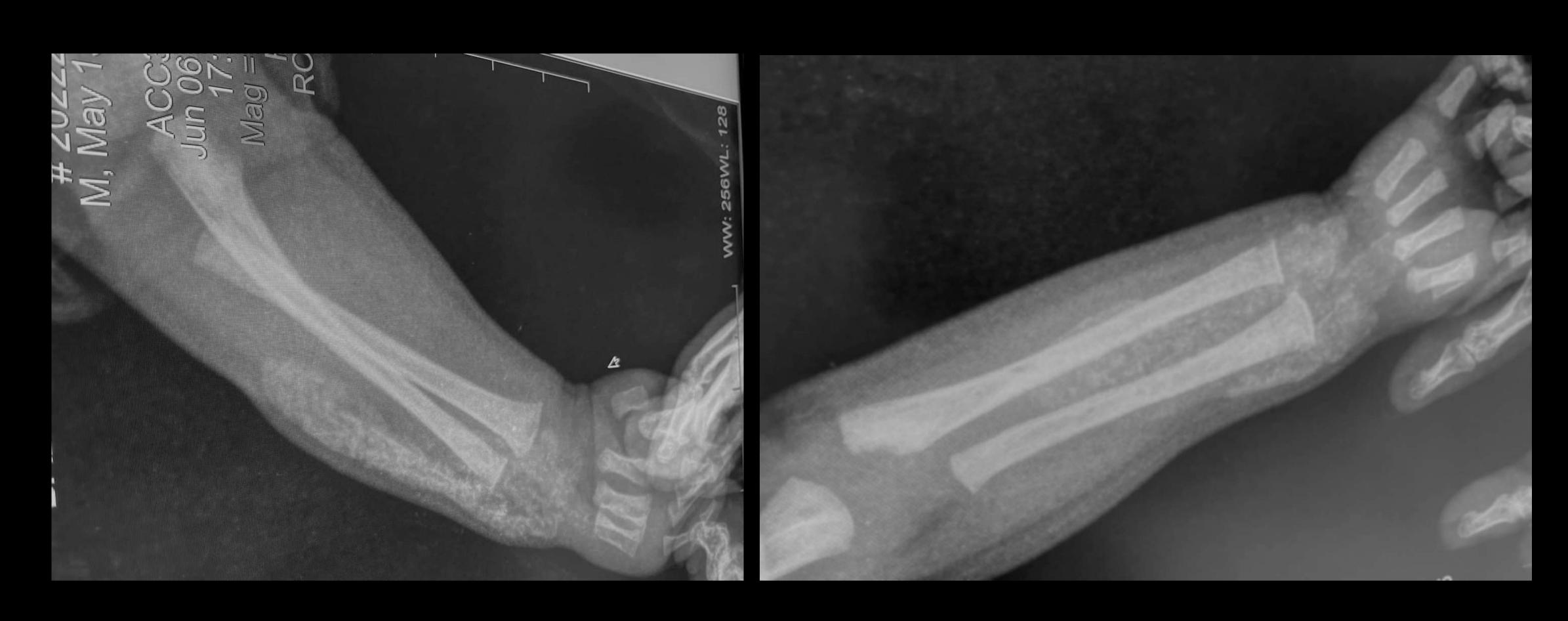

### latrogenic neonatal calcinosis cutis

#### Differentials:

- Calcinosis cutis
- Calciphylaxis
- Dermatomyositis

latrogenic neonatal calcinosis cutis has been reported to occur following antibiotic therapy. It is a self limiting entity and usually resolves spontaneously.